

# INSTRUCTIONAL REVIEW: TRAUMA Blast injuries and heterotopic ossification

# K. A. Alfieri, J. A. Forsberg, B. K. Potter

From Walter Reed National Military Medical Center, Bethesda, Maryland, United States Heterotopic ossification (HO) is perhaps the single most significant obstacle to independence, functional mobility, and return to duty for combat-injured veterans of Operation Enduring Freedom and Operation Iraqi Freedom. Recent research into the cause(s) of HO has been driven by a markedly higher prevalence seen in these wounded warriors than encountered in previous wars or following civilian trauma. To that end, research in both civilian and military laboratories continues to shed light onto the complex mechanisms behind HO formation, including systemic and wound specific factors, cell lineage, and neurogenic inflammation. Of particular interest, non-invasive *in vivo* testing using Raman spectroscopy may become a feasible modality for early detection, and a wound-specific model designed to detect the early gene transcript signatures associated with HO is being tested. Through a combined effort, the goals of early detection, risk stratification, and development of novel systemic and local prophylaxis may soon be attainable.

Keywords: Heterotopic ossification, Blast injury, Combat, Ectopic bone, War wounds, Amputation

## Introduction

The term heterotopic ossification (HO) refers to ectopic bone formation in non-osseous tissue. It has been well described in the literature, with the usual causes in civilian orthopaedic practice due to polytrauma in combination with traumatic brain (TBI) or spinal cord injury (SCI),<sup>1-4</sup> and less frequently with total hip replacement,<sup>5</sup> oncology,<sup>6</sup> and internal fixation of acetabular and elbow fractures.<sup>7-9</sup> Heterotopic ossification was first described in the medical literature over 1000 years ago,<sup>10</sup> but, until recently, understanding of the genetic and biochemical processes behind HO development has been limited.

HO can cause significant loss of function when it forms adjacent to joints, major blood vessels or nerves, and can complicate the use of prostheses following amputation. In fact, in our war-wounded population, it may be the most significant obstacle to functional mobility and return to an active lifestyle or even active duty, affecting amputee and non-amputee patients alike. Treatment of afflicted patients is difficult and requires a dedicated multidisciplinary team approach. Fortunately, most combat casualties that eventually form HO can be managed conservatively. For those patients who develop persistently symptomatic HO, however, the only curative treatment is surgical excision. HO formation, but arguably the most important in both military and civilian trauma is an injury to the central nervous system (CNS). Regardless of the mechanism of injury, TBI and SCI are associated with high rates of HO formation in trauma patient populations.<sup>11</sup> However, HO remains relatively rare in the civilian trauma population, even when considering patients with concomitant TBI or SCI. Previous studies investigating heterotopic ossification in civilian trauma have repeatedly demonstrated rates of HO formation after TBI that were substantively below the rates found in combat casualties who have sustained penetrating injuries.<sup>8,11-14</sup> Steinberg and Hubbard<sup>11</sup> described an incidence of HO of 54% in the thighs of patients with TBI and associated femoral fractures that had undergone intramedullary fixation. This is the most frequent site and highest rate of HO formation with concomitant head injury. Garland<sup>12</sup> found that ectopic bone complicated the extremities of between 11% and 20% of patients with TBI and SCI. The formation of HO in the context of an associated head injury has been reported in 20% of forearm fractures,<sup>8</sup> 52% of femoral shaft fractures,<sup>13</sup> and 0% of tibial shaft fractures.<sup>14</sup> In contrast, we have reported previously that up to 64% of military blast injuries

Several factors are associated with increased

 K. A. Alfieri, MD, Orthopaedic Surgery Resident
 B. K. Potter, MD, Director of Musculoskeletal Oncology and Orthopaedic Research Walter Reed National Military Medical Center, 8901 Rockville Pike, Bethesda, Maryland 20889,

J. A. Forsberg, MD, Director of Orthopaedic Surgery, Combat Casualty Care Directorate Naval Medical Research Center, 503 Robert Grant Avenue, Silver Spring, Maryland 20910, USA.

USA

Correspondence should be sent to Dr B. K. Potter; e-mail: kyle.potter@us.army.mil

10.1302/2046-3758.18.2000102 \$2.00

Bone Joint Res 2012;1:174–9. Received 19 May 2012; Accepted after revision 2 July 2012

Report Documentation Page				Form Approved OMB No. 0704-0188		
Public reporting burden for the collection of information is estimated to average 1 hour per response, including the time for reviewing instructions, searching existing data sources, gathering and maintaining the data needed, and completing and reviewing the collection of information. Send comments regarding this burden estimate or any other aspect of this collection of information, including suggestions for reducing this burden, to Washington Headquarters Services, Directorate for Information Operations and Reports, 1215 Jefferson Davis Highway, Suite 1204, Arlington VA 22202-4302. Respondents should be aware that notwithstanding any other provision of law, no person shall be subject to a penalty for failing to comply with a collection of information if it does not display a currently valid OMB control number.						
1. REPORT DATE AUG 2012		2. REPORT TYPE		3. DATES COVE	RED	
4. TITLE AND SUBTITLE			5a. CONTRACT	NUMBER		
Blast Injuries And	ation		5b. GRANT NUMBER			
		5c. PROGRAM ELEMENT NUMBER				
6. AUTHOR(S)				5d. PROJECT NUMBER		
				5e. TASK NUMBER		
				5f. WORK UNIT NUMBER		
7. PERFORMING ORGANIZATION NAME(S) AND ADDRESS(ES) Walter Reed National Military,8901 Rockville Pike,Bethesda,MI				8. PERFORMING ORGANIZATION REPORT NUMBER		
9. SPONSORING/MONITORING AGENCY NAME(S) AND ADDRESS(ES)				10. SPONSOR/MONITOR'S ACRONYM(S)		
				11. SPONSOR/MONITOR'S REPORT NUMBER(S)		
12. DISTRIBUTION/AVAILABILITY STATEMENT Approved for public release; distribution unlimited.						
13. SUPPLEMENTARY NOTES The original document contains color images.						
14. ABSTRACT Heterotopic ossification (HO) is perhaps the single most significant obstacle to independence, functional mobility, and return to duty for combat-injured veterans of Operation Enduring Freedom and Operation Iraqi Freedom. Recent research into the cause(s) of HO has been driven by a markedly higher prevalence seen in these wounded warriors than encountered in previous wars or following civilian trauma. To that end research in both civilian and military laboratories continues to shed light onto the complex mechanisms behind HO formation, including systemic and wound specific factors, cell lineage, and neurogenic inflammation. Of particular interest, non-invasive in vivo testing using Raman spectroscopy may become a feasible modality for early detection, and a wound-specific model designed to detect the early gene transcript signatures associated with HO is being tested. Through a combined effort, the goals of early detection, risk stratification, and development of novel systemic and local prophylaxis may soon be attainable						
15. SUBJECT TERMS						
16. SECURITY CLASSIFIC	17. LIMITATION OF ABSTRACT	18. NUMBER OF PAGES	19a. NAME OF RESPONSIBLE PERSON			
a. REPORT <b>unclassified</b>	b. ABSTRACT unclassified	c. THIS PAGE unclassified		7	ALDI ONDIDLE I LINDIN	

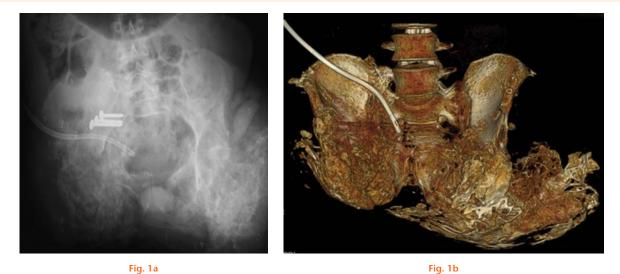

Radiograph (a) and three-dimensional CT rendering (b) of a patient with severe pelvic heterotopic ossification after bilateral hip disarticulations due to combat-related blast injuries.

to an extremity developed HO, with a majority of patients not sustaining associated TBI.<sup>15-17</sup>

There is a significant ongoing effort to discover the environmental, biochemical, and genetic causes of HO, and to develop novel local and systemic prophylaxis to combat this debilitating condition. This manuscript will review the causes of and current treatments for HO, as well as presenting the most recent advances on the topic in basic, translational and clinical science.

## **The military HO epidemic**

The military and medical technology deployed to the battlefield during the wars in Iraq and Afghanistan has increased the likelihood of survival following severe injury when compared with previous conflicts. We can reasonably argue that vastly improved personal protective gear and ubiquitous pre-hospital tourniquet use, coupled with advanced, far-forward surgical and resuscitative techniques have enabled severely injured service members to survive devastating extremity injuries that would previously have been fatal.<sup>18-20</sup> In fact, when applied appropriately, these battlefield medical advances allow approximately 90% of combat casualties to survive their injuries.<sup>19</sup> The epidemic of blast-associated extremity injuries sustained in the current conflicts and subsequent high rate of HO formation are thought to be related (Fig. 1).

Although HO has been reported in the United States Military medical literature since the Civil War,<sup>21,22</sup> we have previously reported an exceptionally high rate of posttraumatic HO formation in veterans of the recent conflicts in Iraq and Afghanistan.<sup>15-17</sup> In those studies, it was found that between 63% and 64% of combat casualties that met the inclusion criteria developed radiologically evident HO. Several variables were found to be associated with both HO formation and severity on univariate analysis, including blast mechanism of injury, amputations within the initial zone of injury, and TBI. On multivariate analysis, an Injury Severity Score (ISS)<sup>23</sup> of  $\geq$  16, age < thirty years, an amputation (especially if performed within the zone of injury) and multiple extremity injuries were independently associated with HO formation.<sup>15-17</sup> Of particular importance is the presence of an amputation, which until recently, was not thought to be associated with HO formation.

Another factor likely to contribute to the formation of HO in combat casualties is the relationship between residual wounds and the zone of injury. We place significant emphasis on preservation of residual limb length and functional joint levels whenever reasonably practicable. This, coupled with an aggressive limb salvage strategy for other severely injured, non-amputated limbs, leads to most wounds being closed within the zone of injury.

#### **Prophylaxis and treatment**

The only medication for treatment or prevention of HO in the United States approved by the Food and Drug Administration (FDA) is the first-generation bisphosphonate etidronate, but the efficacy of this treatment is questionable and it may simply delay HO mineralisation.<sup>24</sup> For civilian patients at risk for developing HO, there are therefore two main practicable prophylactic treatments available that have been demonstrated to be essentially equally effective: low-dose radiation therapy (most commonly 7 Gy given in a single fraction) and long-term oral non-steroidal anti-inflammatory drug (NSAID) therapy.<sup>25-35</sup> Multiple studies and recent meta-analyses have demonstrated the efficacy of both radiotherapy and NSAID treatment; however, patient compliance and gastrointestinal irritation leading to discontinuation may limit the effectiveness of NSAID therapy in some patients.<sup>15,16,25-36</sup> Unfortunately, there are several side

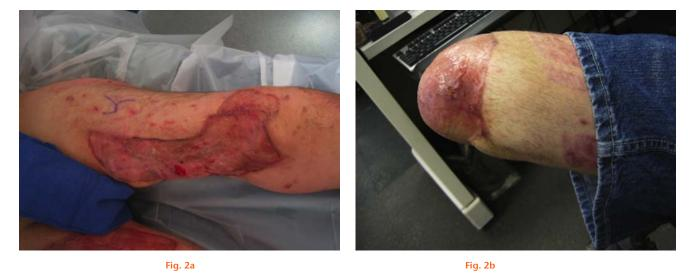

Figure 2a – pre-operative photograph of a medial thigh ulceration in a limb salvage patient with heterotopic ossification (HO) enveloping his femoral vessels and causing secondary knee arthrofibrosis. Figure 2b – clinical photograph of HO ulcerating through the distal aspect of a long transfemoral amputation. Note the skin graft over the terminal portion of the residual limb. Although we advocate avoiding terminal skin grafting of residual limbs whenever practicable, due to the limited available soft-tissue envelope, we are sometimes forced to cover portions of residual limbs with split thickness grafts. Unfortunately, this patient failed conservative therapy and required eventual surgical excision with concomitant resection of the overlying skin graft.

effects, limitations, and complicating factors that make these current prophylactic measures unsuitable for carte blanche utilisation following combat-related injuries.

Radiotherapy is not appropriate for combat-related injuries. There are several contraindications to its use in these patients, including severe systemic polytrauma, open and contaminated wounds requiring serial debridements, and fractures or spine injuries requiring operative stabilisation and fusion. The infrastructure needed to provide radiation therapy is also not logistically feasible in the forward combat-support environment, relegating it to larger, tertiary care medical facilities. Importantly, since current recommendations for HO prophylaxis require delivery of radiotherapy within 48 hours of injury,<sup>26,29,30</sup> most combat casualties would not receive treatment within the appropriate window.

NSAID therapy, while logistically feasible, carries its own set of contraindications in combat-wounded patients. Increased risk of bleeding, delayed fracture healing, impaired renal function and gastritis are all significant relative contraindications. While this is generally true for traditional NSAIDs, celecoxib, a selective cyclooxygenase-2 (COX-2) inhibitor, appears to have a relatively well-tolerated side effect profile, and has been shown to prevent HO formation following surgeries of the hip and acetabulum.<sup>37-39</sup> In fact, we are currently enrolling combat casualties in a prospective, randomised controlled trial to evaluate the effectiveness of COX-2 inhibitors on prevention of HO formation, as well as to assess the adverse side effects in this patient population, including bleeding and delayed long bone fracture healing.<sup>40</sup>

While the risks associated with NSAID and radiotherapy prophylaxis will not change, the best possible practice for

their use in combat casualties is to develop a way to selectively treat patients that are at greatest risk of developing severe HO. Routine treatment for every service member with an extremity injury or amputation is obviously not appropriate based on the aforementioned side-effect profiles of the available therapies. Although advances have been made as discussed below, the authors are aware of no accurate, reproducible means that can reliably portend the eventual development of HO in such patients. Better means of risk stratification are needed to both limit the complications associated with primary prophylaxis, but also as a framework to test new local and systemic therapies currently in development. To this end, the biological process by which HO forms is the subject of research at both military and civilian institutions.

Regardless of the cause of HO, once function has become limited, the only therapy shown to be effective is surgical excision. Our algorithm for treating symptomatic HO begins with an exhaustive trial of conservative therapy. This includes rest, adjustment of pain medication, selected injections and nerve ablations for HO associated with neuromata, and multiple attempts at socket modification for amputees, as well as physical therapy for patients in whom HO is functionally limiting with regard to pain or range of movement. Only patients that fail conservative therapy are candidates for excision (Fig. 2). Fortunately, the rate of persistently symptomatic HO requiring excision is relatively low (approximately 25% of affected amputees), even in our patient population.<sup>16</sup> We have previously reported on the prevalence and risk factors for developing HO in combat casualties,<sup>16</sup> as well as our early experience with and procedures for HO excision from residual limbs. We generally wait an approximate mimimum of six months prior to performing an excision. This gives complex wounds a chance to heal and the ectopic bone time to adequately corticate and mature, which greatly eases dissection and marginal excision while ostensibly minimising the recurrence risks. Currently, we routinely use celecoxib<sup>37</sup> for post-excision HO secondary prophylaxis, but only use peri-operative radiotherapy in the most severe cases due to formerly mentioned concerns for wound healing and our previously reported wound complication rate after excision approaching 25%.<sup>16</sup> Of note, we do not routinely use Technetium-99 scintigraphy or serum alkaline phosphatase to determine maturity of the lesion(s). To our knowledge, we have not had any recurrence of symptomatic HO in well over 100 excisions using this algorithm, including some patients with TBI.

## State of the art: current research into combatrelated HO

It has been hypothesised that HO is caused by both systemic and wound-specific responses to trauma. Current research into HO can be divided into two main areas: 1) identification of the progenitor cells suspected of causing HO; and 2) investigating the biochemical environment that drives osteogenic differentiation of these progenitor cells both systemically and locally. Based on our current understanding of HO formation, we believe that dysregulation of the systemic and local inflammatory system, blast mechanism of injury, delayed wound healing and bacterial colonisation all play a significant role in combat-related HO formation. As mentioned previously, early risk stratification based on wound specific or systemic inflammatory markers is one key area of investigation. In their study of wound effluent and serum cytokines, Evans et al<sup>41</sup> confirmed that an elevated ISS (p = 0.006) is associated with HO formation. They also demonstrated that bacterial colonisation and impaired wound healing were both associated with ectopic bone growth (p < 0.001 and p < 0.005, respectively). Interestingly, serum (IL6, IL10, and MCP1) and wound effluent (IP10 and MIP1α) were individually associated with HO development (both p < 0.05), shedding new light on the role that post-traumatic inflammation plays in the eventual development of HO.

As Evans et al<sup>41</sup> demonstrated in their cytokine study, impaired wound healing is a significant factor in HO development. With that in mind, one of the most promising areas of research involves advanced imaging. Raman Spectroscopy allows for non-destructive and noninvasive *ex vivo* and *in vivo* study of wound conditions at various stages of the healing process.<sup>42</sup> By looking at the vibrational bands specifically associated with the chemical bonds within biological molecules linked with wound healing, Crane et al<sup>43-45</sup> demonstrated signs of ossification and mineralisation very early in the formation of heterotopic bone. Critically, they were also able to show evidence of decreased collagen deposition in wound beds by comparing wounds that healed with those that eventually went on to dehisce.<sup>43</sup> By obtaining this data early in the wound debridement process, we will be able to determine in real time not only those wounds that are likely to heal, but also those wounds that are more likely to form heterotopic bone. This may be useful in developing a wound-specific method of risk stratification, and perhaps combined with other physiological, cellular, histopathological and/or molecular characteristics as part of a multi-modal clinical decision support model.

As described previously, there is a strong correlation between CNS injury and HO formation. Salisbury et al<sup>46</sup> recently published data that demonstrate a significant correlation between injury to the peripheral nervous system (PNS), subsequent neurogenic inflammation and HO formation. In their experiment, mice without functional sensory nerves had significantly reduced amount of quantified HO formation ( $p \le 0.05$ ).<sup>46</sup> The authors attributed this to the decreased expression of substance P (SP) and calcitonin gene-related peptide (CGRP), which contribute to neurogenic inflammation by recruiting mast cells. Likewise, Rodenberg et al47 demonstrated local metalloproteinase-9 (MMP-9) elevation in vivo 48 hours after induction of HO in their murine model using micropositron emission tomography. This preliminary data may be useful in a future prognostic model if MMP-9 is differentially expressed in war wounds that eventually develop HO. A more accurate rat model that reflects they types of wounds sustained by combat casualties, and therefore similar types of HO, will allow future testing ofMMP-9, and several other gene products.

While significant progress has been made deciphering the biochemical milieu associated with the development of HO, the role of the progenitor cells is also being investigated. Recently, our group reported that military service members who sustained high-energy wartime injuries had significantly more muscle-derived connective-tissue progenitor (CTP) cells per gram of tissue than non-injured controls (p < 0.0001).<sup>48</sup> Although wounds had increased quantities of progenitor cells committed to a connective tissue phenotype, these cells were not yet further committed to a form bone.<sup>48</sup> This effect was also confirmed by Jackson et al,<sup>49-51</sup> who demonstrated that muscle-derived progenitor cells present in extremity blast wounds are multipotent and possess the capability to differentiate into osteoblasts, chondrocytes and adipocytes. Therefore, it seems possible that timely intervention may derail this osteoblastic potential in favor of other, more favorable, mesenchymal phenotypes such as muscle, nerve or fat.

Shimono et al<sup>52</sup> were able to prevent HO formation in a murineMatrigel/rhBMP-2 model by targeting chondrogenesis with a highly selective synthetic retinoic acid receptor-gamma agonist (RAR- $\gamma$ ). They went further to demonstrate that mouse mesenchymal stem cells, when treated with RAR- $\gamma$  agonist *in vitro*, lost the ability to differentiate into osteogenic cells.<sup>53</sup>

While there are currently several excellent rodent models that reliably produce HO, they are largely dependent upon exogenous induction, often via injections involving BMP-2 or BMP-4, which we do not feel mimics the same conditions under which HO forms in combat injuries. Tannous et al<sup>54</sup> described a blast-amputation model that was able to consistently produce HO in rat residual limbs. While their technique has potential, possible variations in the blast overpressure delivered to the animal, failure to quantify the systemic inflammatory insult, as well as high mortality using this technique, may limit its applicability. Systemic blast exposure and contamination of the open wounds with both local and hospital-acquired microorganisms is ubiquitous in combat-wounded patients, and likely play a vital role in inflammation and subsequent HO formation in these patients. We are also currently developing a rat model that will, as much as possible, re-create the physiologic insult sustained by combat casualties. These include a reproducible systemic blast overpressure, open fractures, induced wound ischaemia creating a large zone of injury, introduction of an appropriate bioburden, and amputations through the zone of injury.

#### Conclusions

Combat-related and blast-induced HO is exceedingly common and often clinically problematic. The aetiology of blast-induced HO is extremely complex, and our current understanding, while having made great strides recently, remains somewhat rudimentary. HO formation is likely mediated by the complex interaction of both systemic and local wound inflammation, including activation and differentiation of CTPs, likely recruitment of circulating progenitor cells, over expression or suppression of key genes, and blast-related injury mechanism; all of these collectively leading to an intricate cascade of events that eventually produces mature, lamellar bone in non-osseous tissue. While novel prophylactic therapies are the ultimate goal, wound specific-risk stratification of severe extremity injuries would allow current therapies to be employed more judiciously in hopes of increasing patient function and preventing future surgical excisions while minimising prophylaxis side effects.

The views expressed in this article are those of the authors and do not necessarily reflect the official policy or position of the Department of the Navy, Department of the Army, Department of Defense, nor the U.S. Government.

We certify that all individuals who qualify as authors have been listed; each has participated in the conception and design of this work, the analysis of data, the writing of the document, and the approval of the submission of this version; that the document represents valid work; that if we used information derived from another source, we obtained all necessary approvals to use it and made appropriate acknowledgements in the document; and that each takes public responsibility for it.

#### References

- Como JJ, Yowler CJ, Malangoni MA. Extensive heterotopic mesenteric ossification after penetrating abdominal trauma. J Trauma 2008;65:1567.
- Garland DE, Keenan MA. Orthopedic strategies in the management of the adult head-injured patient. *Phys Ther* 1983;63:2004–2009.
- 3. Hoffer MM, Garrett A, Brink J, et al. The orthopaedic management of brain-injured children. J Bone Joint Surg [Am] 1971;53-A:567–577.

- Kaplan FS, Glaser DL, Hebela N, Shore EM. Heterotopic ossification. J Am Acad Orthop Surg 2004;12:116–125.
- Brooker AF, Bowerman JW, Robinson RA, Riley LJ Jr. Ectopic ossification following total hip replacement: incidence and a method of classification. J Bone Joint Surg [Am] 1973;55-A:1629–1632.
- Kypson AP, Morphew E, Jones R, Gottfried MR, Seigler HF. Heterotopic ossification in rectal cancer: rare finding with a novel proposed mechanism. J Surg Oncol 2003;82:132–137.
- Garland DE, Blum CE, Waters RL. Periarticular heterotopic ossification in headinjured adults: incidence and location. J Bone Joint Surg [Am] 1980;62-A:1143–1146.
- Garland DE, Dowling V. Forearm fractures in the head-injured adult. Clin Orthop Relat Res 1983;176:190–196.
- Garland DE, O'Hollaren RM. Fractures and dislocations about the elbow in the head-injured adult. *Clin Orthop Relat Res* 1982;168:38–41.
- Albucasis. On surgery and instruments. Translated by Spink MS and Lewis GL. Berkeley: University of California Press, 1973.
- Steinberg GG, Hubbard C. Heterotopic ossification after femoral intramedullary rodding. J Orthop Trauma 1993;7:536–542.
- Garland DE. Clinical observations on fractures and heterotopic ossification in the spinal cord and traumatic brain injured populations. *Clin Orthop Relat Res* 1988;233:86–101.
- Garland DE, Rothi B, Waters RL. Femoral fractures in head-injuries adults. Clin Orthop Relat Res 1982;166:219–225.
- Garland DE, Toder L. Fractures of the tibial diaphysis in adults with head injuries. *Clin Orthop Relat Res* 1980;150:198–202.
- Forsberg JA, Pepek JM, Wagner S, et al. Heterotopic ossification in high-energy wartime extremity injuries: prevalence and risk factors. J Bone Joint Surg [Am] 2009;91-A:1084–1091.
- Potter BK, Burns TC, Lacap AP, Granville RR, Gajewski DA. Heterotopic ossification following traumatic and combat-related amputations: prevalence, risk factors, and preliminary results of excision. J Bone Joint Surg [Am] 2007;89-A:476–486.
- Potter BK, Burns TC, Lacap AP, Granville RR, Gajewski D. Heterotopic ossification in the residual limbs of traumatic and combat-related amputees. J Am Acad Orthop Surg 2006;14(Suppl):S191–S197.
- Gerhardt RT, De Lorenzo RA, Oliver J, Holcomb JB, Pfaff JA. Out-of-hospital combat casualty care in the current war in Iraq. Ann Emerg Med 2009;53:169–174.
- Kragh JF Jr, Walters TJ, Baer DG, et al. Survival with emergency tourniquet use to stop bleeding in major limb trauma. *Ann Surg* 2009;249:1–7.
- Fox CJ, Gillespie DL, Cox ED, et al. Damage control resuscitation for vascular surgery in a combat support hospital. J Trauma 2008;65:1–9.
- 21. Brackett EG. Care of the amputated in the United States. In: Ireland MW, ed. The medical department of the United States Army in the World War. Vol. 11, pt 1. Washington, DC: Government Printing Office, 1927:713–748.
- 22. Otis GA, Huntington DL. Wounds and complications. In: Barnes JK, ed. The medical and surgical history of the Civil War. Vol. 2, pt 3. Washington, DC: Government Printing Office, 1883:880.
- Baker SP, O'Neill B, Haddon W, Long WB. The injury severity score: a method for describing patients with multiple injuries and evaluating emergency care. J Trauma 1974;14:187–196.
- Haran M, Bhuta T, Lee B. Pharmacological interventions for treating acute heterotopic ossification. *Cochrane Database Syst Rev* 2004;4:CD003321.
- Burd TA, Lowry KJ, Anglen JO. Indomethacin compared with localized irradiation for the prevention of heterotopic ossification following surgical treatment of acetabular fractures. J Bone Joint Surg [Am] 2001;83-A:1783–1788.
- Fransen M, Neal B. Non-steroidal anti-inflammatory drugs for preventing heterotopic bone formation after hip arthroplasty. *Cochrane Database Syst Rev* 2004;3:CD00116.
- Gregoritch SJ, Chadha M, Pelligrini VD, Rubin P, Kantorowitz DA. Randomized trial comparing preoperative versus postoperative irradiation for prevention of heterotopic ossification following prosthetic total hip replacement: preliminary results. Int J Radiat Oncol Biol Phys 1994;30:55–62.
- Matta JM, Siebenrock KA. Does indomethacin reduce heterotopic bone formation after operations for acetabular fractures?: a prospective randomised study . J Bone Joint Surg [Br] 1997;79-B:959–963.
- Moore KD, Goss K, Anglen JO. Indomethacin versus radiation therapy for prophylaxis against heterotopic ossification in acetabular fractures: a randomised, prospective study. J Bone Joint Surg [Br] 1998;80-B:259–263.
- 30. Pakos EE, Ioannidis JP. Radiotherapy vs. nonsteroidal anti-inflammatory drugs for the prevention of heterotopic ossification after major hip procedures: a metaanalysis of randomized trials. *Int J Radiat Oncol Biol Phys* 2004;60:888–895.
- 31. Pellegrini VD Jr, Konski AA, Gastel JA, Rubin P, Evarts CM. Prevention of heterotopic ossification with irradiation after total hip arthroplasty: radiation therapy with a single dose of eight hundred centigray administered to a limited field. J Bone Joint Surg [Am] 1992;74-A:186–200.

- 32. Koelbl O, Seufert J, Pohl F, et al. Preoperative irradiation for prevention of heterotopic ossification following prosthetic total hip replacement results of a prospective study in 462 hips. Strahlenther Onkol 2003;179:767–773.
- Moed BR, Letournel E. Low-dose irradiation and indomethacin prevent heterotopic ossification after acetabular fracture surgery. J Bone Joint Surg [Br] 1994;76-B:895–900.
- 34. Seegenschmiedt MH, Goldmann AR, Martus P, et al. Prophylactic radiation therapy for prevention of heterotopic ossification after hip arthroplasty: results in 141 high-risk hips. *Radiology* 1993;188:257–264.
- Seegenschmiedt M, Goldmann A, Wölfel R, et al. Prevention of heterotopic ossification (HO) after total hip replacement: randomized high versus low dose radiotherapy. *Radiother Oncol* 1993;26:271–274.
- 36. Blokhuis TJ, Frölke JP. Is radiation superior to indomethacin to prevent heterotopic ossification in acetabular fractures?: a systematic review. *Clin Orthop Relat Res* 2009;467:526–530.
- 37. Saudan M, Saudan P, Perneger T, et al. Celecoxib versus ibuprofen in the prevention of heterotopic ossification following total hip replacement: a prospective randomised trial. J Bone Joint Surg [Br] 2007;89-B:155–159.
- 38. Xue D, Zheng Q, Li H, et al. Selective COX-2 inhibitor versus nonselective COX-1 and COX-2 inhibitor in the prevention of heterotopic ossification after total hip arthroplasty: a meta-analysis of randomised trials. Int Orthop 2011;35:3–8.
- Macfarlane RJ, Ng BH, Gamie Z, et al. Pharmacological treatment of heterotopic ossification following hip and acetabular surgery. *Expert Opin Pharmacother* 2008;9:767–786.
- 40. Forsberg JA, Brown TS, Davis T, Elster EA. Trial registered at clinicaltrials.gov, 2012.
- Evans KN, Forsberg JA, Potter BK, et al. Inflammatory cytokine and chemokine expression is associated with heterotopic ossification in high-energy penetrating war injuries. J Orthoo Trauma 2012:Epub.
- 42. Andrew Chan KL, Zhang G, Tomic-Canic M, et al. A coordinated approach to cutaneous healing: vibrational microscopy and molecular biology. J Cell Mol Med 2008;12;2145-54.:.
- Crane NJ, Brown TS, Evans KN, et al. Monitoring the healing of combat wounds using Raman spectroscopic mapping. Wound Repair Regen 2010;18:409–416.
- 44. Crane NJ, O'Brien FP, Forsberg JA, Potter BK, Elster EA. Developing a toolbox for analysis of wounded warrior biopsies: vibrational spectroscopy. *Proc SPIE Int Soc Opt Eng* 2011;7895:13.
- Crane NJ, Elster EA. Vibrational spectroscopy: a tool being developed for the noninvasive monitoring of wound healing. J Biomed Opt 2012;17:010902.
- 46. Salisbury E, Rodenberg E, Sonnet C, et al. Sensory nerve induced inflammation contributes to heterotopic ossification. J Cell Biochem 2011;112:2748–2758.

- Rodenberg E, Azhdarinia A, Lazard ZW, et al. Matrix metalloproteinase-9 is a diagnostic marker of heterotopic ossification in a murine model. *Tissue Eng Part A* 2011;17:2487–2496.
- Davis TA, O'Brien FP, Anam K, et al. Heterotopic ossification in complex orthopaedic combat wounds: quantification and characterization of osteogenic precursor cell activity in traumatized muscle. J Bone Joint Surg [Am] 2011;93-A:1122–1131.
- Jackson WM, Aragon AB, Bulken-Hoover JD, Nesti LJ, Tuan RS. Putative heterotopic ossification progenitor cells derived from traumatized muscle. J Orthop Res 2009;27:1645–1651.
- Jackson WM, Aragon A, Djouad F, et al. Mesenchymal progenitor cells derived from traumatized human muscle. J Tissue Eng Regen Med 2009;3:129–138.
- Nesti LJ, Jackson WM, Shanti RM, et al. Differentiation potential of multipotent progenitor cells derived from war-traumatized muscle tissue. J Bone Joint Surg [Am] 2008;90-A:2390–2398.
- Shimono K, Morrison TN, Tung WE, et al. Inhibition of ectopic bone formation by a selective retinoic acid receptor alpha-agonist: a new therapy for heterotopic ossification? J Orthop Res 2010;28:271–277.
- Shimono K, Tung WE, Macolino C, et al. Potent inhibition of heterotopic ossification by nuclear retinoic acid receptor-gamma agonists. *Nat Med* 2011;17:454–460.
- Tannous O, Griffith C, O'Toole RV, Pellegrini VD Jr. Heterotopic ossification after extremity blast amputation in a Sprague-Dawley rat animal model. J Orthop Trauma 2011;25:506–510.

#### Funding statement:

 Grants have been received supporting clinical, translational, and basic science combatrelated heterotopic ossification and wound healing research from CDMRP, US Navy, BUMED and PROPR.

#### Author contributions:

- K. A. Alfieri: Principal author: formal manuscript draft preparation, relevant literature search and review (data collection)
- B. K. Potter: Senior author: drafted proposed manuscript outline (study design), reviewed and edited manuscript repeatedly including final manuscript draft
- J. A. Forsberg: Head orthopaedic scientist for HO-related projects at our affiliated lab, revision of manuscript for scientific content and merit (data analysis)

## ICMJE Conflict of Interest:

None declared

©2012 British Editorial Society of Bone and Joint Surgery. This is an open-access article distributed under the terms of the Creative Commons Attributions licence, which permits unrestricted use, distribution, and reproduction in any medium, but not for commercial gain, provided the original author and source are credited.