

REPORT DOCUMENTATION PAGE				Form Approved OMB No. 0704-0188	
The public reporting burden for this collection of information is estimated to average 1 hour per response, including the time for reviewing instructions, searching existing data sources, gathering and maintaining the data needed, and completing and reviewing the collection of information. Send comments regarding this burden estimate or any other aspect of this collection of information, including suggestions for reducing the burden, to the Department of Defense, Executive Service Directorate (0704-0188). Respondents should be aware that notwithstanding any other provision of law, no person shall be subject to any penalty for failing to comply with a collection of information if it does not display a currently valid OMB control number.					
PLEASE DO NOT RETURN YOUR FORM TO THE ABOVE ORGANIZATION.					
1. REPORT DATE (DD-MM-YYYY) 10-12-2009		2. REPORT TYPE final		3. DATES COVERED (From - To) 01/15/2006-05/31/2009	
4. TITLE AND SUBTITLE A Novel Approach for Sub-Threshold Detection and Prevention of Laser Injury in Ocular Tissue				5a. CONTRACT NUMBER FA9550-06-1-0082	
				5b. GRANT NUMBER AFOSR-2006-00007A	
				5c. PROGRAM ELEMENT NUMBER	
6. AUTHOR(S) van Kuijk, Frederik Motamedi, Massoud				5d. PROJECT NUMBER AFOSR-05-NL373	
				5e. TASK NUMBER	
				5f. WORK UNIT NUMBER	
7. PERFORMING ORGANIZATION NAME(S) AND ADDRESS(ES) The University of Texas Medical Branch at Galveston 301 University Boulevard Galveston, TX 77555				8. PERFORMING ORGANIZATION REPORT NUMBER  CON 15224;59068-BR 01;426980	
9. SPONSORING/MONITORING AGENCY NAME(S) AND ADDRESS(ES) Office of Sponsored Programs 301 University Blvd. Galveston, Texas 77591-0156 phone: 409) 266-9417				10. SPONSOR/MONITOR'S ACRONYM(S)  OSP	
				11. SPONSOR/MONITOR'S REPORT NUMBER(S)  FRS 426980	
12. DISTRIBUTION/AVAILABILITY STATEMENT Limited for AFOSR use only. Material has not yet been published.					
13. SUPPLEMENTARY NOTES See attached MS-word document with detailed final report					
14. ABSTRACT Aim I. Development of a novel fluorescence imaging technique, for in vivo detection of retinal pigment epithelium lesions following exposure to laser radiation. We acquired a new custom-built multi wavelength scanning laser ophthalmoscope (SLO) for multi spectral in vivo fluorescence imaging of animal retina following laser exposure. The imaging system was optimized for retinal imaging in aged Brown Norway rats. In order to induce laser lesions in the retina in vivo, we integrated the surgical laser system with our ophthalmoscope and we obtained images of the rat retina from animals following laser exposure. Aim II. Demonstrate that preconditioning of retina by using chronic low dose light exposure or transient sub threshold exposure to thermal insult induces a desirable adaptive response that could provide retina protection against subsequent supra-threshold laser exposure. Duplicate experiments suggested an effect of pre-conditioning, in that the heated animals required a higher laser power to show RPE changes by fundus autofluorescence. Subsequently, we found that post-exposure conditioning showed an even more consistent protection. Pre-and post conditioning upregulated Heat Shock Proteins effectively.					
15. SUBJECT TERMS Multi-modal imaging, Protection against laser exposure, Pre-exposure conditioning, Post-exposure conditioning.					
16. SECURITY CLASSIFICATION OF:			17. LIMITATION OF ABSTRACT	18. NUMBER OF PAGES	19a. NAME OF RESPONSIBLE PERSON
a. REPORT	b. ABSTRACT	c. THIS PAGE			Frederik van Kuijk, MD, PhD
C	C	C	SAR		19b. TELEPHONE NUMBER (Include area code) 409-747-5401



# DEFENSE TECHNICAL INFORMATION CENTER

*Information for the Defense Community*

DTIC® has determined on 11/30/2010 that this Technical Document has the Distribution Statement checked below. The current distribution for this document can be found in the DTIC® Technical Report Database.

**DISTRIBUTION STATEMENT A.** Approved for public release; distribution is unlimited. *pec AFMC AFOSR/RSL*

**© COPYRIGHTED;** U.S. Government or Federal Rights License. All other rights and uses except those permitted by copyright law are reserved by the copyright owner.

**DISTRIBUTION STATEMENT B.** Distribution authorized to U.S. Government agencies only (fill in reason) (date of determination). Other requests for this document shall be referred to (insert controlling DoD office)

**DISTRIBUTION STATEMENT C.** Distribution authorized to U.S. Government Agencies and their contractors (fill in reason) (date of determination). Other requests for this document shall be referred to (insert controlling DoD office)

**DISTRIBUTION STATEMENT D.** Distribution authorized to the Department of Defense and U.S. DoD contractors only (fill in reason) (date of determination). Other requests shall be referred to (insert controlling DoD office).

**DISTRIBUTION STATEMENT E.** Distribution authorized to DoD Components only (fill in reason) (date of determination). Other requests shall be referred to (insert controlling DoD office).

**DISTRIBUTION STATEMENT F.** Further dissemination only as directed by (inserting controlling DoD office) (date of determination) or higher DoD authority.

*Distribution Statement F is also used when a document does not contain a distribution statement and no distribution statement can be determined.*

**DISTRIBUTION STATEMENT X.** Distribution authorized to U.S. Government Agencies and private individuals or enterprises eligible to obtain export-controlled technical data in accordance with DoDD 5230.25; (date of determination). DoD Controlling Office is (insert controlling DoD office).

**FINAL REPORT: January 15, 2006 to May 31, 2009**

**Title: A Novel Approach for Sub threshold Detection and Prevention of Laser Injury in Ocular Tissue**

Grant: #FA9550-06-1-0082

Institution: University of Texas Medical Branch

Frederik J.G.M. van Kuijk, MD, PhD, Principal Investigator

Department of Ophthalmology and Visual Sciences

University of Texas Medical Branch

700 University Boulevard

Galveston TX 77555-1106

Phone 409-747-5411

Fax 409-747-5402

Email [fjvankui@utmb.edu](mailto:fjvankui@utmb.edu)

Massoud Motamedi, PhD, Co-Principal Investigator

Center for Biomedical Engineering

301 University Boulevard

Galveston TX 77555

Phone 409-772-6118

Fax 409-772-0751

Email [mmotamed@utmb.edu](mailto:mmotamed@utmb.edu)

**20101110210**

*This progress report includes data that shall not be disclosed outside the government or outside evaluators under contract to the Government and shall not be duplicated, used, or disclosed – in whole, or in part, for any purposes other than to evaluate the proposal. However, if an award is made to this offeror as a result of - or in connection with - the submission of these data, the Government shall have the right to duplicate, use, or disclose the data to the extent provided in the resulting contract, grant, or cooperative agreement. This restriction does not limit the Government's right to use information contained in these data if they are obtained from another source without restriction.*

B. Manuscripts: pending

C. Scientific Personnel supported by this grant.

Frederik J.G.M. van Kuijk, MD, PhD, PI

Massoud Motamedi, PhD, Co-PI

Brent Bell, B.S. – Biomedical Engineer

Adam Boretsky, B.S. – Laser Research Technician/graduate student

D. Inventions: None

E. Collaborations: Daniel X. Hammer, PhD  
Biomedical Imaging Group Leader  
Physical Sciences Inc.  
20 New England Business Center,  
Andover MA 01810  
hammer@psicorp.com  
Phone: 978-738-8224

Dr. Hammer is an expert at *in vivo* imaging of the eye. He has developed equipment and software to allow adaptive optics based images of the posterior pole of the eye. Dr. Hammer will contribute his equipment and software; we have shown him the benefit of its use in human and rodents.

F. Honors: None

G. Key Findings and Results.

**Aim I. Development of a novel fluorescence imaging technique, for *in vivo* detection of retinal pigment epithelium lesions following exposure to laser radiation.**

We acquired a new custom-built multi wavelength scanning laser ophthalmoscope (SLO) for multi spectral *in vivo* fluorescence imaging of animal retina following laser exposure. The imaging system was optimized for retinal imaging in aged Brown Norway rats of at least 12 months of age and used fundus autofluorescence at 488 nm and 514 nm. These images could be subtracted to allow quantitative analysis of parameters such as lipofuscin density, shown in figure 1. In order to induce laser lesions in the retina *in vivo*, we integrated the surgical laser system with our ophthalmoscope. Subsequently we obtained white light and AF images of the rat retina from several animals and produced sub-threshold laser lesions which were followed in time as shown in figures 2 and 3. Preliminary histopathology did not show histological changes in the retina following this level

of exposure, figure 3E. This was surprising as the sub-threshold lesions are readily shown with fundus autofluorescence. Histopathology showed no disruption of the retinal layers with laser powers at near threshold, indicating that autofluorescence also is able to detect changes in chemical composition which can not be visualized with histopathology using standard H&E stains. We hypothesize that the autofluorescence induces photo-chemical changes in the tissues which may not lead easily detectable histological changes. In order to explore these results further a second instrument was acquired with OCT capabilities. An example of spectral domain OCT of the Brown Norway rat is shown in figure 4. Due to the extensive disruption caused by hurricane IKE experiments to monitor sub-threshold laser tissue interaction with autofluorescence and OCT are pending at this time and those results will be communicated to the program officer in the future.



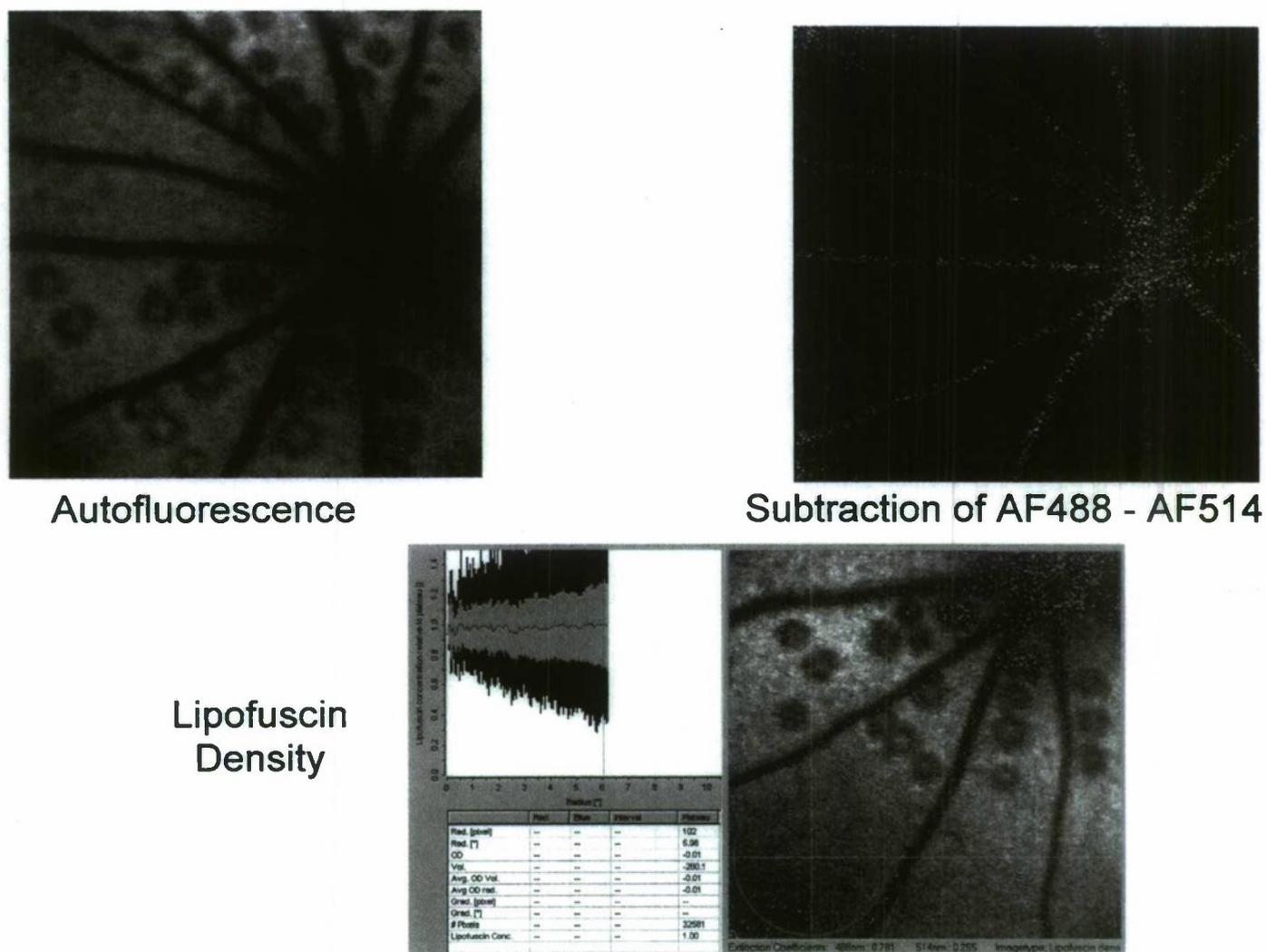

**Figure 1.** Fundus Autofluorescence image at 488 nm of animal following laser exposure (upper left). The changes in autofluorescence are different at 488 and 514 nm, allowing for the appearance of the dark lesions in the subtracted image (upper right). Quantitative analysis of lipofuscin density shows minimal change at this time point (bottom).



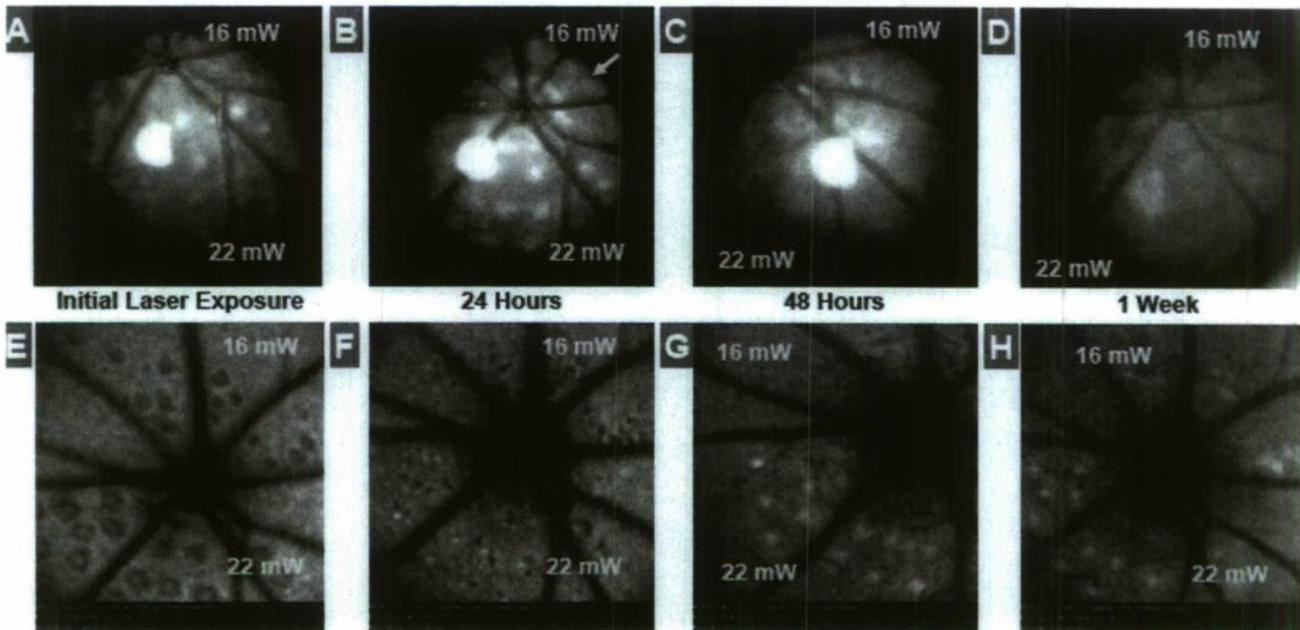

**Figure 2.** A-D white light funduscopy of near-threshold and super-threshold laser lesions in a Brown Norway rat. Both 16 mW and 22mW lesions appear as distinct white spots that fade entirely after a period of 48 hours. E-H: corresponding autofluorescence imaging of a Brown Norway rat. (E) AF image immediately after near-threshold and supra-threshold laser exposure (16 and 22 mW). (F) AF image at 24 hours shows the healing process occurring in the 16 mW lesions and the periphery of the 22 mW lesions. (G) AF images at 48 hours exhibit the reappearance of the higher powered lesions as hyperfluorescent spots. (H) In contrast to the white light funduscopy image. AF imaging 1 week still shows the clearly defined hyperfluorescent spots from 22 mW lesions and amorphous areas corresponding to the 16 mW laser exposure.



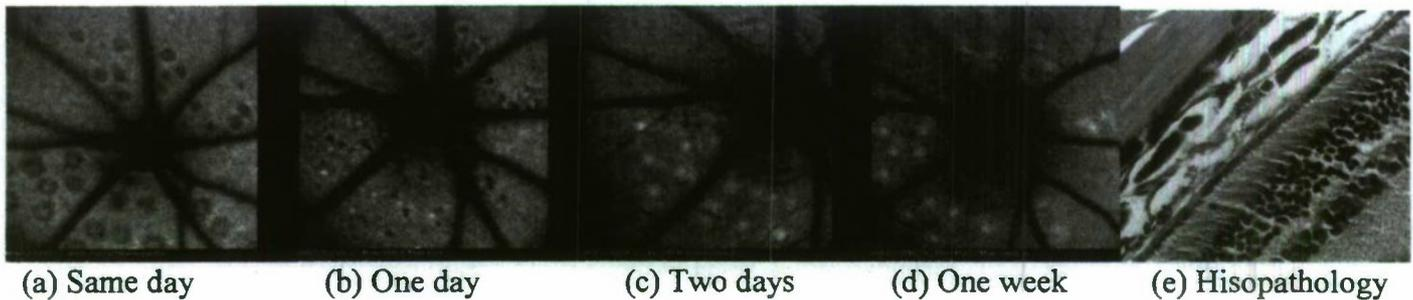

**Figure 3.** AF image of near-threshold (16 mW, above the disc) and supra-threshold laser (22 mW, below the disc) lesions in a Brown Norway rat. (a) AF image immediately after laser exposures. (b) 24 hour AF image shows the healing process occurring in the 16 mW lesions and the periphery of the 22 mW lesions. (c) 48 hours AF image exhibit the reappearance of the higher powered lesions as hyper-fluorescent spots. (d) 1 week AF image still shows the clearly defined hyperfluorescent spots from the 22 mW lesions and amorphous areas corresponding to the 16 mW laser exposures. (e) Histopathology of sections through the laser lesions does not reveal any changes.



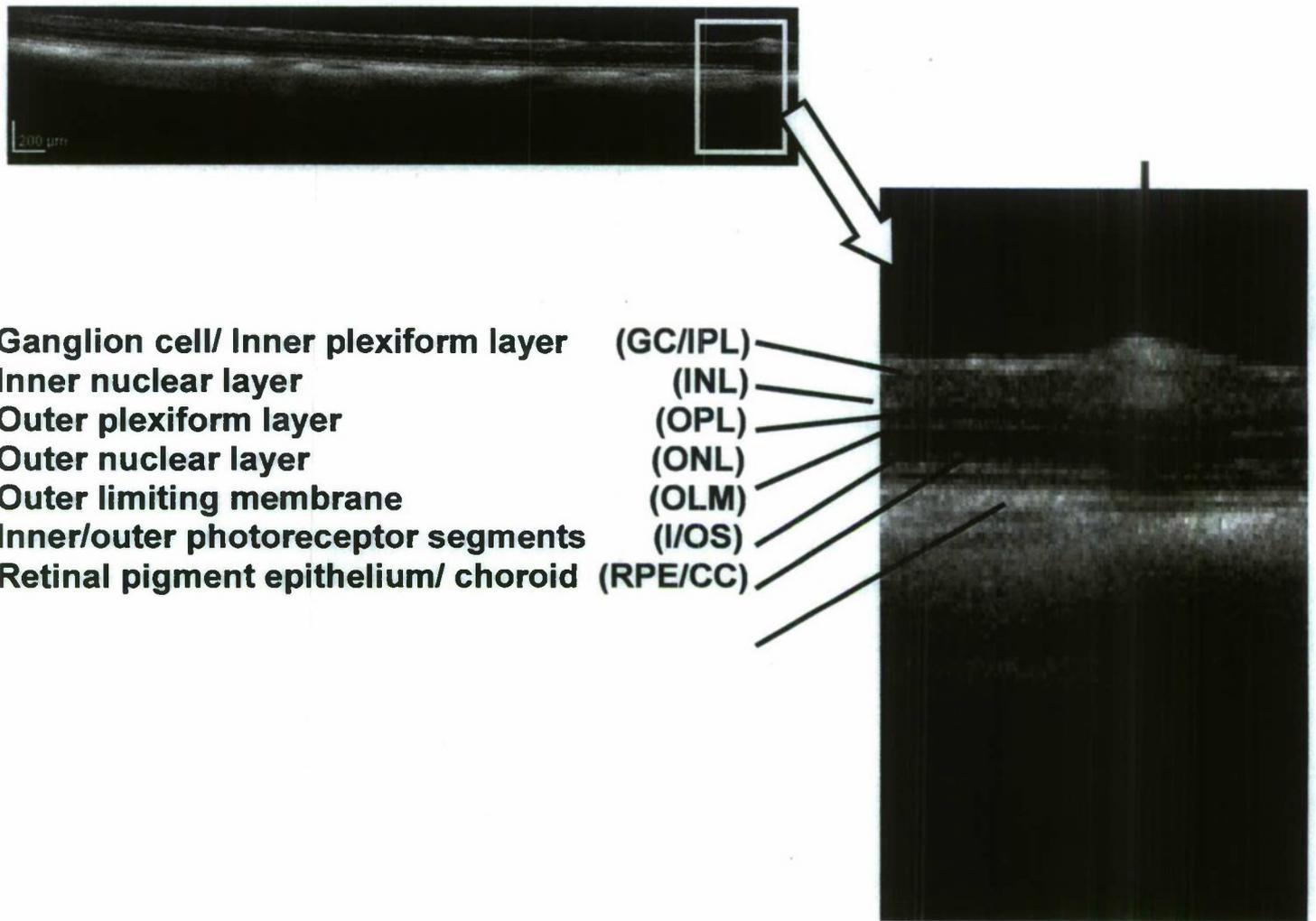

**Figure 4.** Spectral domain OCT imaging of the Brown Norway Rat retina. The various layers in the retina can be easily identified. The prominence near the red arrow is a major blood vessel causing a shadow in the remainder of the image.

**Aim II. Demonstrate that preconditioning of retina by using chronic low dose light exposure or transient sub threshold exposure to thermal insult induces a desirable adaptive response that could provide retina protection against subsequent supra-threshold laser exposure.**

**Description of experiments.** Since we identified the Brown Norway Rat as an excellent animal model several pre-conditioning experiments were carried out. Hyperthermia was induced in the rats to upregulate HSP synthesis by submerging the animals in a water bath at 42°C. The rectal temperature of each animal was monitored to insure that core body temperature remained above 41°C for 20 minutes, figure 6. A Coherent Ultima argon-ion laser operating at 514 nm was used to create photo-thermal damage with an exposure time of 100 ms and a 0.10 mm spot size to photocoagulate the retina of pigmented rats. Upregulation of HSPs was established through quantification of heat shock transcription factors responsible for activation of multiple heat shock proteins (i.e. HSP40/70/90/110) and NFκB was measured to further verify cellular stress response.

**Results.** Duplicate experiments suggested an effect of pre-conditioning, in that the heated animals required a higher laser power to show RPE changes by fundus autofluorescence, figure 5F. This result could not be consistently duplicated initially and further standardization of laser application was required. This was accomplished by using contact lenses during the laser application to avoid aberrations at the cornea interphase. In addition, we developed a color photography system for rodents as shown in figure 2 A-D. It demonstrated that the lesions change with time but that this change can also be easier documented by fundus autofluorescence as shown in figure 5. The data shown in figure 7 indicate a substantial upregulation of HSPs under the conditions used. The experiments were carried out in collaboration with scientists at Brooks City Base who also set up a RPE culture facility which was used for *in vitro* pre-conditioning experiments. They have used the same pre-conditioning parameters for the *in vitro* pre-conditioning experiments that were established at UTMB for the animal model. Lesion Healing in Control Eye vs. Heat Treated Eye was established first using Pre-exposure thermal conditioning. The results can be summarized as follows, see figure 8.

- Initial lesion size in heat treated eye is ~20% less than in the control eye
- Heat Treated eye shows sharp decline in lesion appearance 6 hours after laser exposure
- Final lesion size in both eyes 72 hours post laser are equal despite initial differences
- HSP expression is at a maximum during laser exposure but declines significantly in the following 72 hours

Post-exposure thermal conditioning was done to allow upregulation of HSP closer to the actual laser exposure. Control subjects retain characteristics of heightened retinal damage (i.e. circular shape and areas of high intensity in FAF imaging. Conditioned subjects exhibit signs of decreased retinal damage (i.e. diffuse lesion areas at relatively low intensity values), see figure 9.



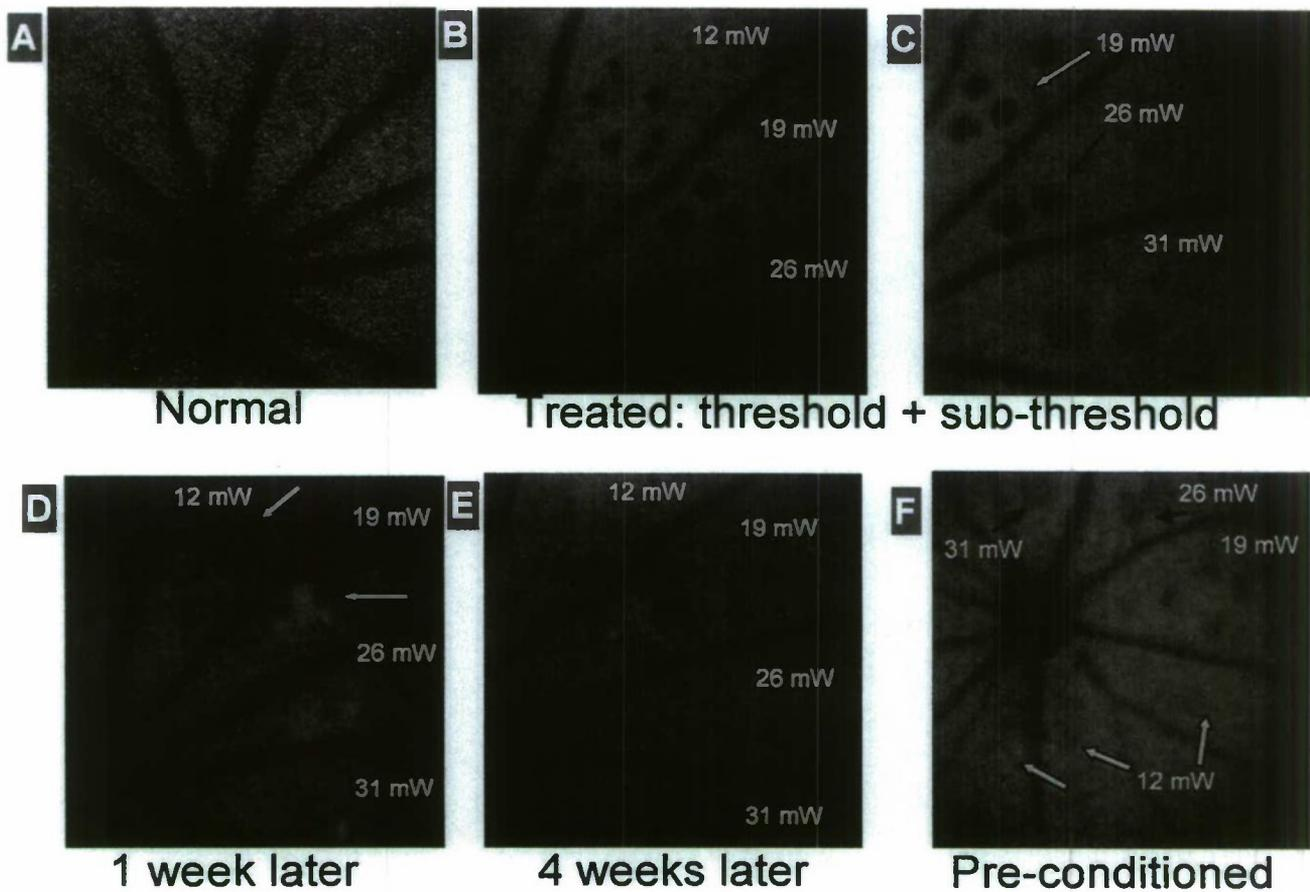

**Figure 5.** A. Normal autofluorescence image of Brown Norway rat. B + C. AF image immediately after supra-threshold laser (26 or 31 mW, black arrows) and sub-threshold laser (12 or 19 mW, blue arrows). AF images 1 week (D) 4 weeks (E) and thermally pre-conditioned with heat (F) after laser treatment. It shows that there is a healing process, which is most complete in the area of laser with the lowest power settings (group of 6 spots, 12 mW exposure). Most importantly, sub-threshold laser damage was not visible in a heat pre-conditioned animal.

### Heat Conditioning (Rat 43, 44, 45, 46)



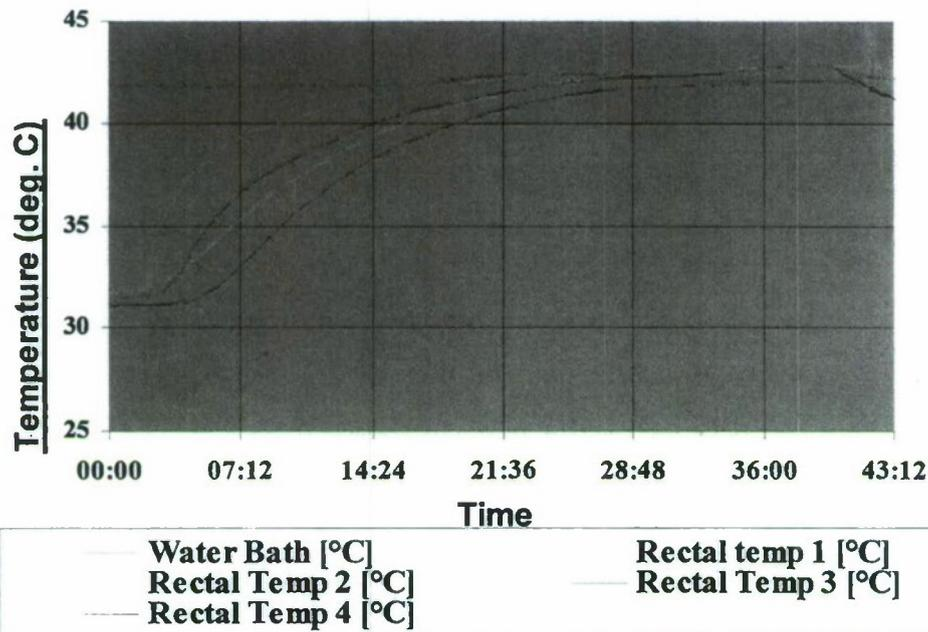

**Figure 6.** Example of heat conditioning of 4 animals using a rectal probe to measure body temperature.

### Average Heat Shock Transcription Factor Expression (Control [t=0] v. 18 Hours Post Heating, n=6 each group)

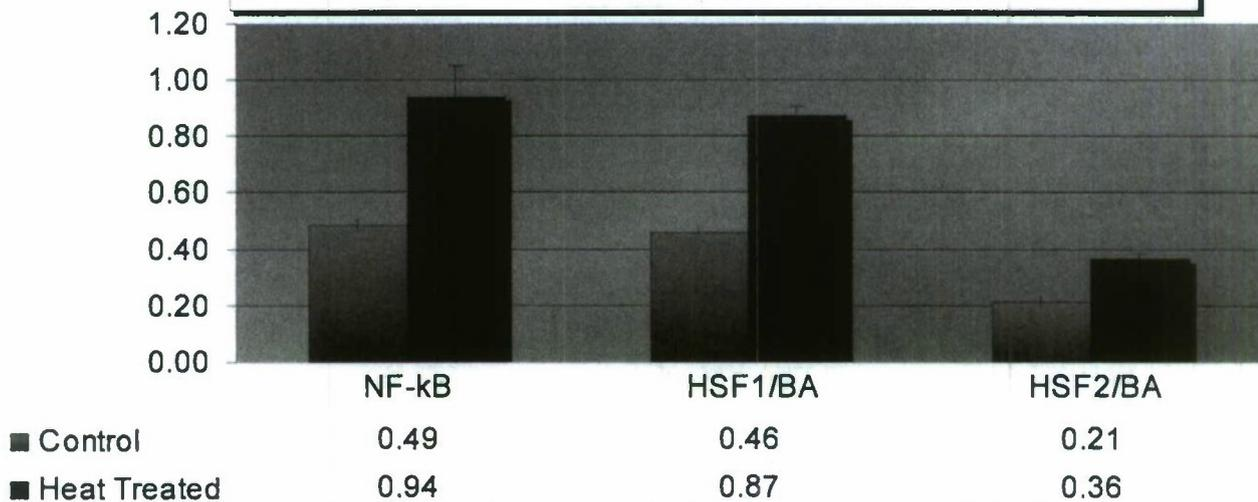

Upregulation of NF- $\kappa$ B and heat shock transcription factors 1 & 2.

**Figure 7.** Western Blot Analysis of Stress Response and HSP Upregulation



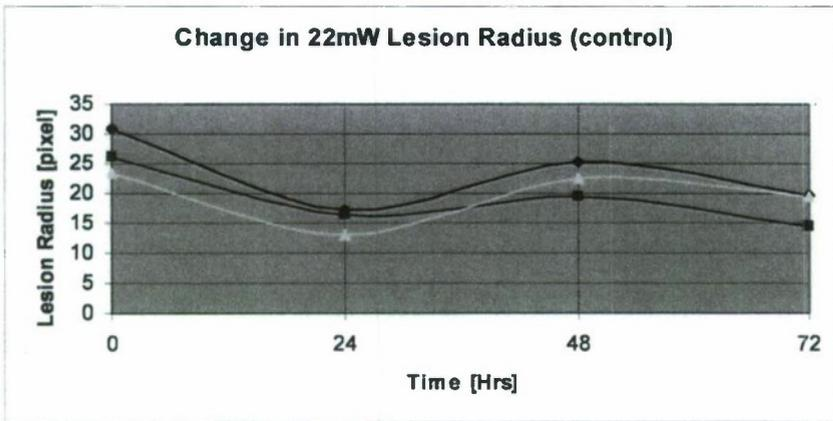

**Figure 8.** Changes in lesion size following laser exposure in Brown Norway Rats, N=6. Thermal conditioning was performed 18 hours prior to laser exposure. Initially the lesions are smaller in the pre-conditioned group of animals. In addition, there is a sharp decline in the lesion of the pre-conditioned animals; however this difference disappears in 72 hours.



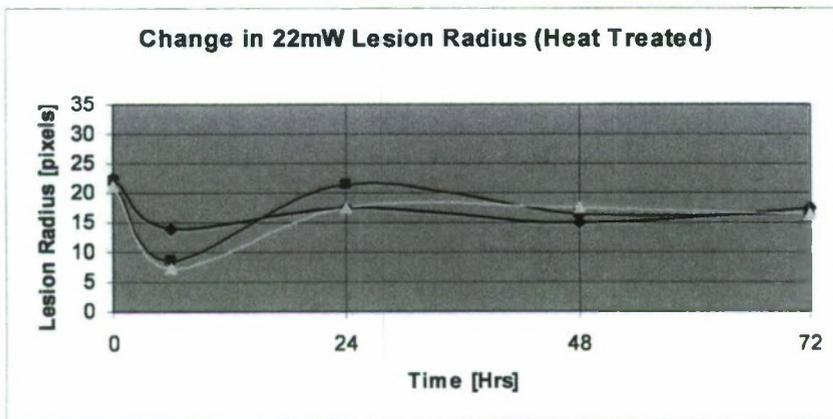

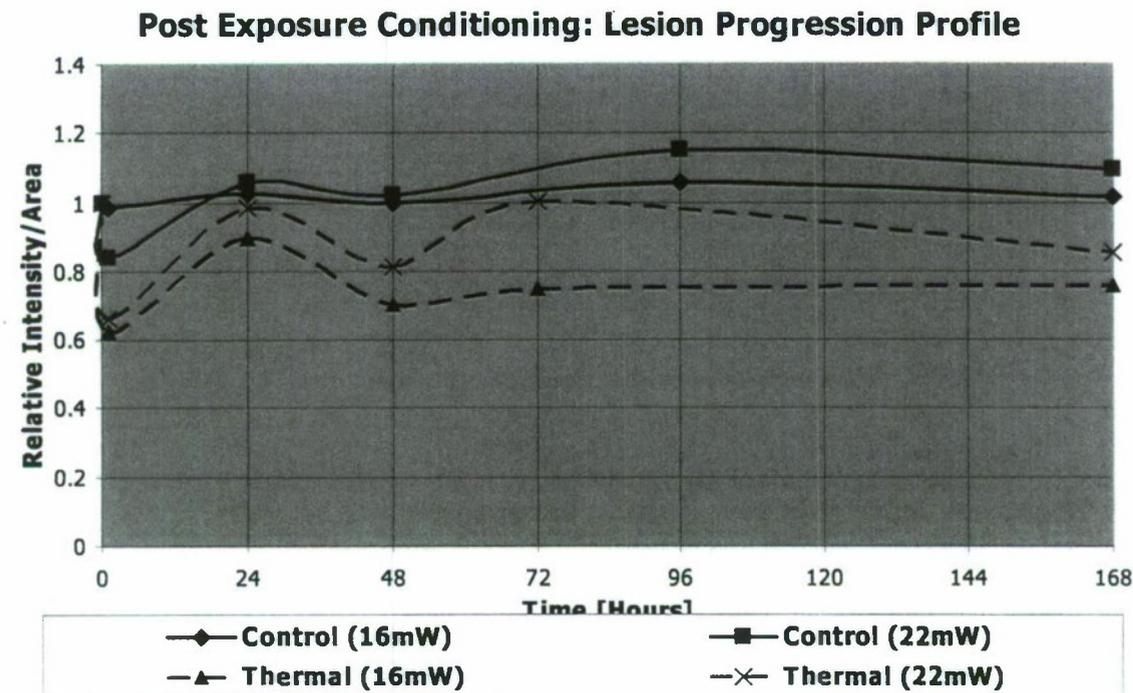

**Figure 9.** Lesion progression at 16 and 22 mW, n=6 animals, 5 lesions evaluated per animal per laser power. Thermal conditioning procedure performed in < 1 hr immediately after laser exposure.

**Conclusions:**

- **Established a new model that enables effective utilization of promising molecular imaging techniques including Fundus autofluorescence (AF).**
- **Demonstrated that AF is a highly sensitive tool for the detection of sub-threshold laser-induced retinal injury.**
- **Demonstrated that AF can be used as an effective non-invasive tool to reevaluate MPEL for laser safety and monitor the healing response of retina following laser-induced injury.**
- **Demonstrated that thermal pre-conditioning can be used to improve protection in rat retina against laser exposure**
- **Discovered a novel thermal conditioning approach that can be used to minimize laser-induced injury in the retina following laser exposure**
- **Developed the imaging parameters for multi-modal image-based platform (I.E. AF, IR and OCT) that can be used to evaluate the retinal response to laser-induced injury in small animal models.**
- **Preliminary studies using conventional H & E staining techniques failed to reveal any histological changes in the retina of the animals that received sub-threshold laser treatment and in which laser-induced changes in the autofluorescence features of retina were observed in vivo following laser treatment.**