

MECHANICAL TISSUE RESUSCITATION TREATMENT REDUCES BRAIN TISSUE VOLUME AND INTRACEREBRAL HEMORRHAGE AND INCREASES BLOOD PERFUSION IN A TRAUMATIC BRAIN INJURY MODEL IN SWINE

M. Morykwas*, Z. Zheng, A. Bryant, L. Argenta
Department of Plastic and Reconstructive Surgery
Wake Forest University School of Medicine
Winston-Salem, NC 27157-1075

ABSTRACT

Each major war tends to have a ‘signature injury’, with traumatic brain injury (TBI) associated with the Iraq war (Operation Iraqi Freedom II and Operation Enduring Freedom) due to the high incidence of personnel injured by IED (improvised explosive devices). Based upon successful outcomes in a rat model, this study in swine examined the efficacy of application of either 50 or 100 mm Hg vacuum to a controlled cortical impact (focal injury). Based on MRI and histological analysis, 100 mm Hg applied immediately after injury and continued for 72 hours was more efficacious than 50 mm Hg in decreasing the volume of injured tissue and the volume of hemorrhage.

1. INTRODUCTION

A greater percentage of military personnel are surviving injuries that were fatal in previous wars due to better protective equipment, improvements in polytrauma care, and more expeditious transport to facilities capable of providing higher levels of care.(Bagg, 2006; Gawande, 2005) Each major war tends to have a ‘signature injury’, with traumatic brain injury (TBI) associated with the Iraq war (Operation Iraqi Freedom II and Operation Enduring Freedom) due to the high incidence of personnel injured by IED (improvised explosive devices).(Colombo, 2008; Galarneau, 2008; Ritenour, 2008; Warden, 2006) For injured personnel evacuated to Walter Reed who sustained injuries from hostile forces, 28% had TBI with the percentage rising to 50% of patients in the ICU.(Colombo, 2008; Warden 2006)

While obvious, the brain is encased in a bony cavity which limits its ability to swell. Following injury, the volume of the tissue can not increase so the pressure within the brain increases, similar to other compartment syndromes. The pressure quickly rises above local blood pressure, causing ischemia and decreasing the amount of available oxygen. The decrease in oxygen is associated with decreased outcomes.(Bardt, 1998; Chesnut, 1993; Ritenour, 2008; van den Brink, 2000) Two types of brain edema are present: vasogenic edema in which the

blood brain barrier (BBB) is damaged by mechanical injury or autodestructive mediators (or both) and protein rich exudate derived from plasma shifts from the vasculature into the tissue; and cytotoxic brain edema which is characterized by intracellular water accumulation.(Menon, 1999; Untenberg, 2004) Edema due to secondary injury progresses over 24 to 72 hours.(Kawamata, 2007) This progression of secondary injury is responsible for the “talk and die” phenomena in which patients with apparent mild TBI progressively decline and either die or lapse into a permanent vegetative state.(Davis, 2007)

A wide variety of pharmacologic interventions have been proposed, with some in clinical trials, but none have proven to be successful enough to be routinely implemented.(Bullock, 1995; McIntosh, 1996; McKeating, 1998; Morgan-Kossmann, 2001). A potential problem with pharmacologic interventions is that several cascades are initiated, and trying to block a single point among the several pathways is not effective. As a non-specific surgical alternative, decompressive craniectomy is routinely performed on patients with traumatic brain injury with increased intracranial pressure that is non-refractory to medical measures. While it does not address any specific factor, removal of a window from the skull allows for the brain tissue to expand outside of the cranial vault and decreases pressures. In a prospective, randomized trial it has been associated with good long term results – not just life or death, but also quality of life.(Timofeev, 2006)

Application of sub-atmospheric pressure (The V.A.C.TM:KCI, San Antonio, TX) has been extremely successful in treating a wide variety of soft tissue injuries and conditions of increased pressure system. It currently is used in the Iraq theater for treatment of soft tissue wounds, particularly those of the extremities.(Covey, 2006; Geiger, 2008; Leininger, 2006) It is also used to successfully treat injuries associated with high energy trauma.(Dedmon, 2007; Stannard, 2006) Due to the differential in pressure between the vacuum dressing and the tissues, fluid flows from the tissue into the device, decreasing the intrastitial pressure and volume and allowing for successful treatment and closure of wounds associated with compartment syndromes (both of the

Report Documentation Page			Form Approved OMB No. 0704-0188		
Public reporting burden for the collection of information is estimated to average 1 hour per response, including the time for reviewing instructions, searching existing data sources, gathering and maintaining the data needed, and completing and reviewing the collection of information. Send comments regarding this burden estimate or any other aspect of this collection of information, including suggestions for reducing this burden, to Washington Headquarters Services, Directorate for Information Operations and Reports, 1215 Jefferson Davis Highway, Suite 1204, Arlington VA 22202-4302. Respondents should be aware that notwithstanding any other provision of law, no person shall be subject to a penalty for failing to comply with a collection of information if it does not display a currently valid OMB control number.					
1. REPORT DATE 2010		2. REPORT TYPE		3. DATES COVERED 00-00-2010 to 00-00-2010	
4. TITLE AND SUBTITLE Mechanical Tissue Resuscitation Treatment Reduces Brain Tissue Volume and Intracerebral Hemorrhage and Increases Blood Perfusion in a Traumatic Brain Injury Model in Swine			5a. CONTRACT NUMBER		
			5b. GRANT NUMBER		
			5c. PROGRAM ELEMENT NUMBER		
6. AUTHOR(S)			5d. PROJECT NUMBER		
			5e. TASK NUMBER		
			5f. WORK UNIT NUMBER		
7. PERFORMING ORGANIZATION NAME(S) AND ADDRESS(ES) Wake Forest University School of Medicine, Department of Plastic and Reconstructive Surgery, Winston-Salem, NC, 27157-1075			8. PERFORMING ORGANIZATION REPORT NUMBER		
9. SPONSORING/MONITORING AGENCY NAME(S) AND ADDRESS(ES)			10. SPONSOR/MONITOR'S ACRONYM(S)		
			11. SPONSOR/MONITOR'S REPORT NUMBER(S)		
12. DISTRIBUTION/AVAILABILITY STATEMENT Approved for public release; distribution unlimited					
13. SUPPLEMENTARY NOTES To be presented at The 27th Army Science Conference (ASC), sponsored by the Assistant Secretary of the Army (Acquisition, Logistics and Technology), will be held at the JW Marriott Grande Lakes, Orlando, Florida, November 29 - December 2, 2010.					
14. ABSTRACT Each major war tends to have a ?signature injury&#8223;, with traumatic brain injury (TBI) associated with the Iraq war (Operation Iraqi Freedom II and Operation Enduring Freedom) due to the high incidence of personnel injured by IED (improvised explosive devices). Based upon successful outcomes in a rat model, this study in swine examined the efficacy of application of either 50 or 100 mm Hg vacuum to a controlled cortical impact (focal injury). Based on MRI and histological analysis, 100 mm Hg applied immediately after injury and continued for 72 hours was more efficacious than 50 mm Hg in decreasing the volume of injured tissue and the volume of hemorrhage.					
15. SUBJECT TERMS					
16. SECURITY CLASSIFICATION OF:			17. LIMITATION OF ABSTRACT Same as Report (SAR)	18. NUMBER OF PAGES 7	19a. NAME OF RESPONSIBLE PERSON
a. REPORT unclassified	b. ABSTRACT unclassified	c. THIS PAGE unclassified			

extremities and abdomen). (Lee, 2005; Perez, 2007; Yang, 2006) Within the fluid that is removed are soluble factors associated with inflammation and healing. (Moues, 2008; Stechmiller, 2006) The removed fluid may also contain non-native factors detrimental to healing including toxins, venom and chemotherapeutic agents. (Morykwas, 1999a; Van Gossler, 2000) We have shown that application of sub-atmospheric pressure to crush injuries removes myoglobin in the fluid, preventing its entry into the systemic circulation and preventing its eventual damage to the kidneys. (Morykwas, 2002)

In traumatic, focal brain injuries there is the central area of necrosis (death due to trauma) which is surrounded by a 'halo' of damaged tissue which progressively dies due to sequela of the above mentioned cascades. This is similar to burn injuries, in which there is the zone of coagulation (death due to thermal injury), surrounded by the zone of stasis (tissue progressively dies due to ischemia, re-perfusion injury, infection, etc.) In a swine model of partial thickness burn injury, application of sub-atmospheric pressure was able to successfully save the tissues in the zone of stasis – tissues that in the burns treated with the standard of care did progressively die. (Morykwas, 1999b)

Combining the results of applying sub-atmospheric pressure to successfully removing soluble factors and toxins with the ability to interrupt the cascades with result in death of cells in the zone of stasis in burn injuries was the impetus to apply sub-atmospheric pressure to a cortical injury in a rat model. In our preliminary study examining the treatment of controlled cortical impact injuries to rat brains, application of sub-atmospheric pressure was successful in significantly decreasing water content and volume of the injured area, and also significantly decreasing levels of excitatory amino acids and lactate in treated animals compared to non-sub-atmospheric pressure treated animals. (Argenta, 2008) These results led to the current study in which sub-atmospheric pressure is applied to a focal injury on the gyrencephalic brain of swine.

2. MATERIALS AND METHODS

2.1 Animal Model

Twenty one female domestic pigs (22-33 kg) were procured and randomly divided into three groups: operated sham (n=3); controlled cortical impact (CCI) non-treated (n=7); CCI MTR 50 mm Hg treated (n=5); or CCI MTR 100 mm Hg treated (n=6). For creation of the CCI, animals were anesthetized and a 17 mm diameter craniotomy was performed over the right front parietal cortex. A pneumatic impactor pistol was used with the plunger parameters of 15 mm diameter, 12 mm in depth,

2.7m/s velocity, and 250ms dwell time. For MTR treatment, a sterile vacuum dressing was placed in the bony defect and either 50 mm Hg or 100 mm Hg vacuum was applied continuously for 72 hours. All procedures were approved by the Institutional Animal Care and Use Committee (IACUC) of Wake Forest University.

2.2 Intracranial Pressure Monitoring

A 2 mm diameter hole on the contralateral side was drilled through the cranium 4mm lateral to midline and 4 mm posterior to the bregma. Intracranial pressures (ICP) were monitored by inserting PA-C40 pressure probe around 2 cm in depth (cranial bone thickness is 4-6 mm) and recorded by DSI telemetry units (Data Sciences International; St. Paul, MN). The ICP data were collected every 30 min without interferences such as the animal running or jumping. Total numbers of animals measured: Injured (n=5); Injured + MTR 100 mm Hg (n=6); Injured + MTR 50 mm Hg (n=5); and sham surgery (n=3).

2.3 MRI Procedures

MRI was performed with a GE (Milwaukee, WI) Signa EchoSpeed 1.5-T scanner. Animals were maintained under isoflurane anesthesia and placed in 8-channel HR Brain coil. Localizer scans were run. Parameters analyzed included: MR sagittal T1 imaging; coronal T2 imaging; coronal MPGR (Multi-Planar Gradient Echo); Axial T2* Contrast Enhanced Perfusion (0.2 ml/Kg Magnevist contrast by power injection). Anatomic images were collected using the routine head protocol for coronal T2 enhanced fast spin-echo (FSE-XL, TE 84.82 msec, TR 8000 msec, slice thickness/gap 2/0 mm, field of view [FOV] 13 cm, matrix 128 × 128, number of excitations [NEX] 4, Scan time was 6 minutes). T2*-weighted gradient-echo MR imaging is useful in the detection of old intracerebral hemorrhage. Coronal MPGR (Multi-Planar Gradient Echo, TR 616 msec, TE 11 msec, flip angle 15 degrees, thickness/gap 2 / 0 mm, FOV 13x13 cm, matrix 128 x 128, NEX 2, scan time was 5 min 23 sec) was performed.

All MRI measurements were performed on TeraRecon workstation. Total contusion injured brain volumes were measured in all coronal MR T2 weighted images as the sum of all injury areas in both groups. The injured area was identified and traced as a hyperintense region ipsilateral to the injured site. There was a large area of T2 hyperintensity (edema) sometimes associated with hypointensity (hemorrhage) and herniation in T2-weighted images. Totals analyzed: Injured only (n= 7); 50 mm Hg treated (n=5); 100 mm Hg treated (n=7).

2.4 Histology

All animals were euthanized and perfused with 4% paraformaldehyde through the ascending aorta 9 days post-injury. The brain was removed and postfixed in the same fixative solution overnight at 4°C. After rinsing in PBS, the brains were placed in 30% sucrose at 4°C before they were snap-frozen in O.C.T. (Sakura Finetek USA, Inc. Torrance, CA). The brains were kept at -80°C until use. Coronal sections of the injured area were cut into 50 µm in thickness using a cryostat (Leica, Germany), mounted, and kept frozen until use. Sections were collected every 1.6 mm through the entire injured area over 1.76 cm. Sections were examined after staining with haematoxylin and eosin (H&E). Areas of necrosis, hemorrhage, and non-artifact cavities were used to estimate volume by approximating slices through an ellipsoid. Totals analyzed: Injured only (n= 4); and 100 mm Hg treated (n=4). One animal treated with 50 mm Hg was analyzed due to perfusion problems.

3. RESULTS

3.1 Contusion Volume by MR T2 Weighted Images

Total contusion injured brain volumes were measured in all coronal MR T2 weighted images as the sum of all injury areas in all three groups groups. The injured area was identified and traced as a hyperintense region ipsilateral to the injured site. There was a large area of T2 hyperintensity (edema) sometimes associated with hypointensity (hemorrhage) and herniation in T2-weighted images. (Figure 1)

Three days after CCI, the mean contused brain tissue volume was $3.44 \pm 1.14 \text{ cm}^3$ for the MTR 100 mm Hg treated animals. This is significantly ($p < 0.01$) smaller than with the volume for the injured only animals ($6.59 \pm 1.76 \text{ cm}^3$) in non-treated injured animals and the animals treated with 55 mm Hg ($9.49 \pm 3.71 \text{ cm}^3$). The difference between the injured only and the 50 mm Hg treated animals was not significantly different. (Fig. 2)

3.2 Injured Tissue Volume by Histological Analysis

At 9 days after injury, histopathologic results demonstrated major neuronal tissue loss and intracerebral hemorrhage in non-treated injured brains (Figure 3 left), which confirmed that hypointense lesions seen on T2-weighted and gradient echo MR images were hemosiderin deposits of hemorrhages after injury. Less neuronal loss and hemorrhage in the injured area were observed after 100 mm Hg MTR treatment (Figure 3 right). Mean estimated volume of death and damage for 100 mm Hg treated animals was $387.8 \pm 205.1 \text{ mm}^3$. Mean estimated volume of death and damage for injured, non-treated animals was $808.75 \pm 361.7 \text{ mm}^3$. The estimated volume of death and damage for the 50 mm Hg treated animal was 728.73 mm^3 .

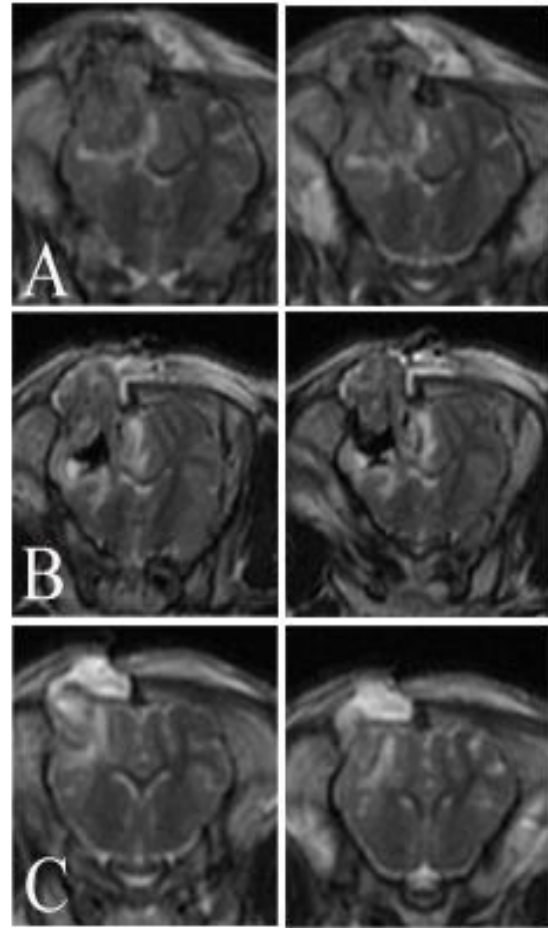

Fig 1. Representative T2-weighted MR images of pig brain Injury with/out MTR treatments. Brain tissue injured volume was measured in each coronal T2 weighed MRI. A is injured only, B is injured pig treated with 50 mmHg MTR and C is injured pig treated with 100 mmHg MTR.

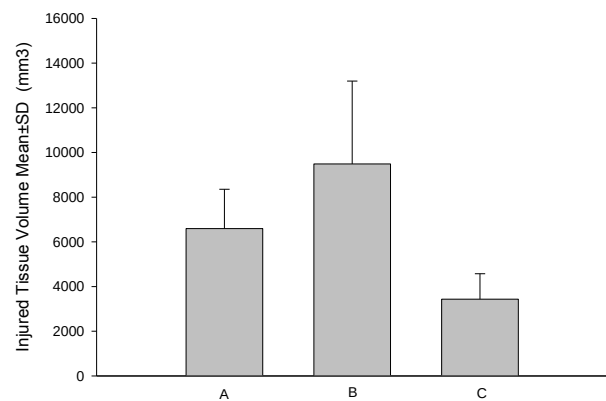

Figure 2. The mean total brain tissue injury volumes measured in T2-weighted MR images. A is injured only, B is injured with 50 mmHg MTR and C is injured pig treated with 100 mmHg MTR.

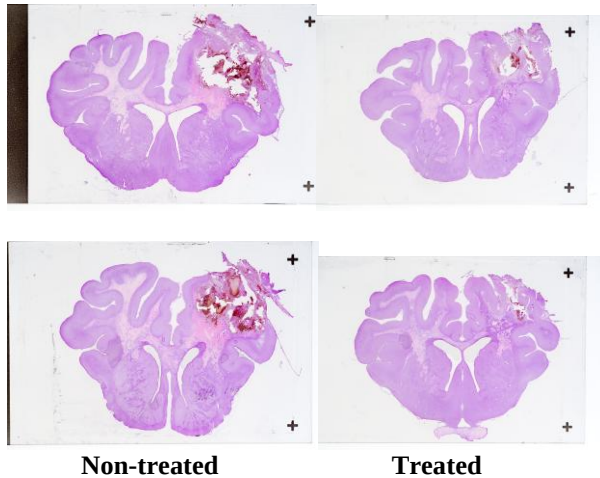

Figure 3. Left. Injured, non-treated brain slices 9 days post injury. Right. Injured, MTR (100 mm Hg, 72 hour treatment) treated brain slices 9 days post injury. Slices are 3 mm apart through the center of CCI site. H&E. Original magnification 2X.

3.3 Intracerebral Hemorrhage Volume

The total intracerebral hemorrhage volume was measured in all positive coronal images of MRI gradient echo. (Figures 4 and 5). The mean hemorrhage volume in injured only, non-treated animals (N=7) is $375.75 \pm 348.9 \text{ mm}^3$. The mean hemorrhage volume in animals treated with MTR 50 mmHg is $606.84 \pm 364.05 \text{ mm}^3$. The mean hemorrhage volume in injured animals with MTR 100mmHg treatment (C) is $53.31 \pm 67.81 \text{ mm}^3$ (N=6). The mean volume for the animals treated with 100 mm Hg is significantly ($p < 0.01$) smaller than untreated and those treated with 50 mm Hg. There is no statistical difference comparing injured only animals to those in the 50 mm Hg group.

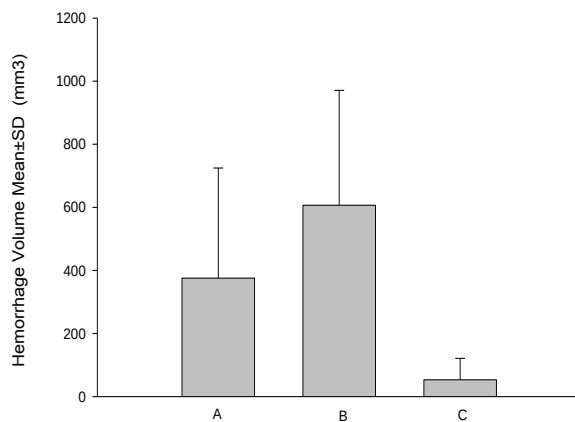

Figure 4. Volume of hemorrhage in (A) injured, non-treated animals, (B) animals treated with 50 mm Hg, and (C) animals treated with 100 mm Hg for 72 hours.

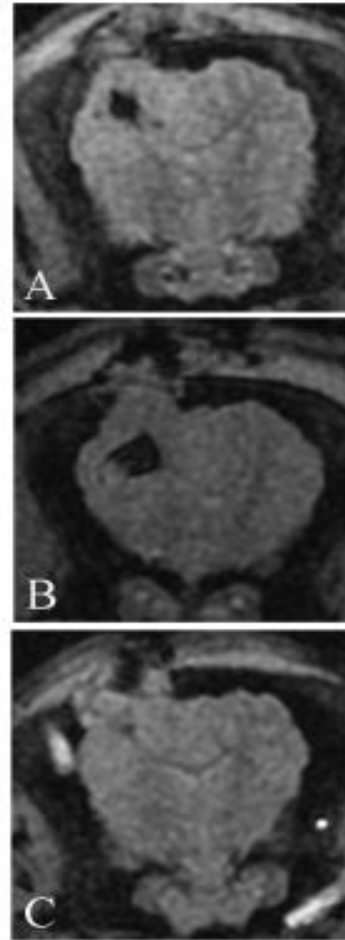

Figure 5. Representative gradient echo MR images of pig brain Injury with/out MTR treatments. Brain tissue injured volume was measured in each coronal T2 weighed MRI. A is injured only, B is injured animal treated with 50 mmHg MTR, and C is injured animal treated with 100 mmHg MTR for 72 hours.

3.4 Intracranial Pressure

The intracranial pressure for those animals treated with 100 mm Hg was consistently lower than for the operated sham animals, injured only, and also those treated with 50mm Hg. Animals treated with 50 mm Hg consistently exhibited higher intracranial pressures than all other groups. (Figure 6)

4. DISCUSSION

Traumatic brain injuries consist of both primary injury, tissue that is damaged or killed from the insult, and secondary injury, cells and tissue that progressively die due to pathophysiological cascades resulting in increased cerebral edema and decreased cerebral blood flow. These cascades include the release of excitatory

(EAA) and toxic amino acids, focal and global ischemia with concomitant increases in lactate, and changes in water content – all of which may lead to delayed or chronic neuronal death.

Cell death following traumatic brain injury is biphasic, with initial, primary death due to the trauma itself, then an ongoing, secondary apoptotic or necrotic death as sequela to the release of excitatory amino acids, buildup of lactate, etc.(McIntosh, 1996; Raghupathi, 2004) (The release of excitatory amino acids (glutamate, aspartate) cause a disturbance in ion homeostasis via agonist opened channel, thus increasing energy demand and increasing lactate production.(Alessandri, 1999; Bullock, 1995) Microdialysis studies of human patients who have suffered a traumatic brain injury show very high levels (up to 50 X normal) in patients with focal contusions and in patients with secondary ischemic events, with elevated levels lasting up to four days post injury.(Zauner, 1997; Zoremba, 2007) Elevated levels of glutamate have been shown to be correlated with increased levels of lactate. This increase in lactate is reflective of increased energy demand during periods of impaired supply (ischemia), and is inversely related to patient outcome. (Zauner, 1997) Lactate production leads to apoptotic neuronal cell death.(14, 16) Relevant to this study, lactate increases following controlled cortical impact, both in rats and swine. (Alessandri, 2003; Thomale, 2007)

Initiation of a variety of cascades result in the release of excitatory amino acids, ions shifts, release of proteases, oxygen radicals, complement proteins and other immune mediators cause concomitant activation of the neuroinflammation cascade. (Morganti-Kossmann,

2001) Disruption of the blood brain barrier (BBB) allows for transfer of intravascular proteins to the interstitium and for migration of neutrophils into the brain tissue. (Morganti-Kossmann, 2001) This results in inflammation at the injured site with release of inflammatory mediators including cytokines and adhesion molecules. (McKeating, 1997; McKeating, 1998; Morganti-Kossmann, 2001; 26-31)

Related to a non-specific treatment, the major thrust of this study is to apply controlled, localized sub-atmospheric pressure (vacuum or ‘negative pressure’) to the craniotomy site, decreasing edema and removing soluble mediators. As shown by the initial results, application of 100 mm Hg sub-atmospheric pressure to the site of injury decreased both the volume of injured tissue and the volume of hemorrhage following injury. It is not known why the animals treated with 50 mm Hg exhibited a greater volume of death and hemorrhage than the control, non-treated animals.

Additional analysis of MRI data currently being performed is perfusion and MR spectroscopy data. Complimentary computer programs are being developed to allow for expansion of human analysis to a porcine brain for perfusion and MR spectroscopy analysis. Baseline scans in un-injured animals have been collected and all scans await processing to determine the effects of application of sub-atmospheric on both perfusion and metabolic changes in the injured area. Current studies are determining the length of time the sub-atmospheric pressure needs to be applied, and also the delay between injury creation and the efficacious application of sub-atmospheric pressure.

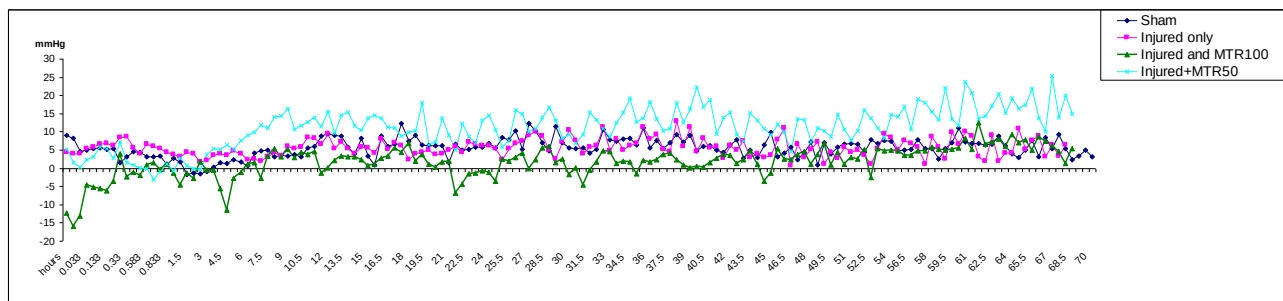

Figure 6. The mean intracranial pressures (ICP) monitoring in swine following a traumatic brain injury with and without 50 or 100 mm Hg MTR treatment for 3 days post injury. The ICP was recorded every 30 minutes in each animal. X axis = hours (up to 72). Y axis is intra cranial pressure in mm Hg.

5. CONCLUSIONS

This study demonstrates that the use of mechanical tissue resuscitation (MTR) treatment reduces the extent of brain tissue injury when applied immediately post injury. MTR treated animals demonstrated a decrease in intracerebral hemorrhage and neuronal tissue loss. Further studies are required to determine efficacy of MTR with increasing times between CCI injury and application of MTR. If MTR shows similar efficacy is conserving brain tissue following a reasonable delay in application, the technique will be a major advancement in the treatment of personnel with TBI.

The decrease in severity of injury may allow for return of combat personnel to active duty following relatively minor injury, or may decrease the severity of impairment following more significant injuries.

ACKNOWLEDGMENTS

We would like to thank Wei Du, MD for her assistance with histological processing and analysis. This work was supported by the DOD traumatic brain injury program through a grant to M. Morykwas (DoD award number W81XWH-09-1-0437).

REFERENCES

- Alessandri B, Doppenberg E, Bullock R, Woodward J, Choi S, Koura S, Young HF, 1999: Glucose and lactate metabolism after severe head injury: Influence of excitatory neurotransmitters and injury type. *Acta Neurochir (Suppl)* 75:21-24.
- Alessandri B, Heimann A, Filippi R, Kopacz L, Kempinski O, 2003: Moderate controlled cortical contusion in pigs: effects on multi-parametric neuromonitoring and clinical relevance. *J Neurotrauma* 20:1293-1305.
- Argenta LC, Morykwas MJ, Zheng Z, Wagner W, Tatter S, 2008: Controlled negative pressure reduces brain edema and modulates brain metabolites in a brain injury model. abstract *J Neurotrauma* 25:930.
- Bagg MR, Covey DC, Powell ET, 2006: Levels of Medical care in the Global War on Terrorism. *J Am Acad Orthop Surg*. 14:S7-S9.
- Bardt TF, Unterberg AW, Hartl R, Kiening KL, Schneider GH, Lanksch WR, 1998: Monitoring of brain tissue PO₂ in traumatic brain injury: Effect of cerebral hypoxia on outcome. *Acta Neurochir Suppl* 71:153-56.
- Bullock R, Zauner A, Myseros JS, Marmarou A, Woodward JJ, Young HF, 1995: Evidence for prolonged release of excitatory amino acids in severe human head trauma. *Ann New York Acad Science* 290-297.
- Chesnut RM, Marshall LF, Klauber MR, Blunt BA, Baldwin N, Eisenberg HM, Jane JA, Marmarou A, Foulkes MA, 1993: The role of secondary brain injury in determining outcome from severe head injury. *J Trauma* 34:216-22.
- Colombo CJ, Mount CA, Popa CA, 2008: Critical care medicine at Walter Reed Army Medical Center in support of the global war on terrorism. *Crit Care Med* 36(7Supp):S388-94.
- Covey DC, 2006: Combat orthopaedics: a view from the trenches. *J Am Acad Orthop Surg*. 14:S10-17.
- Davis DP, Kene M, Vilke GM, Sise MJ, Kennedy F, Eastman AB, Velky T, Hoyt DB, 2007: Head-injured patients who "Talk and die": The San Diego perspective. *J Trauma* 62:277-281.
- Dedmond BT, Kortesis B, Ponger K, Simpson J, Argenta J, Kulp B, Morykwas M, Webb LX, 2007: The use of negative pressure wound therapy (NPWT) in the temporary treatment of soft-tissue injuries associated with high-energy open tibial shaft fractures. *J Orthop Trauma* 21:11-17.
- Galarneau MR, Woodruff SI, Dye JL, Mohrle CR, Wade AL, 2008: Traumatic brain injury during Operation Iraqi Freedom: findings from the United States Navy-Marine Corps Combat Trauma Registry. *J Neurosurg* 108:950-57.
- Gawande A: Casualties of War – Military Care for the Wounded from Iraq and Afghanistan, 2005. *N Engl J Med* 351:2471-75.
- Geiger S, McCormick F, Chou R, Wandel AG, 2008: War wounds: lessons learned from Operation Iraqi Freedom. *Plast Reconstr Surg* 122:146-53.
- Kawamata T, Katayama Y, 2007: Cerebral contusion: a role model for lesion progression. *Progress Brain Res* 161:235-241.
- Lee AT, Fanton GS, McAdams TR, 2005: Acute compartment syndrome of the thigh in a football athlete: a case report and the role of vacuum-assisted wound closure dressing. *J Orthop Trauma* 19:748-50.
- Leininger BE, Rasmussen TE, Smith DL, Jenkins DH, Coppola C, 2006: Experience with wound VAC and delayed primary closure of contaminated soft tissue injuries in Iraq. *J Trauma* 61:1207-11.
- McIntosh TK, Smith DH, Meaney DF, Kotapka MJ, Gennarelli TA, Graham DI, 1996: Neuropathological sequelae of traumatic brain injury: Relationship to neurochemical and biomechanical mechanisms. *Lab Invest* 74:315-342.
- McKeating EG, Andrews PJD, 1998: Cytokines and adhesion molecules in acute brain injury. *Brit J Anesth* 80:77-84.
- McKeating EG, Andrews PJD, Signorini DF, Mascia L, 1997: Transcranial cytokine gradients in patients requiring intensive care after acute brain injury. *Brit J Anesth* 78:520-23.

- Menon, DK, 1999: Cerebral protection in severe brain injury: physiological determinants of outcome and their optimization. *Brit Med Bull* 55:226-58.
- Morganti-Kossmann MC, Rancan M, Otto VI, Stahel PF, Kossmann T, 2001: Role of cerebral inflammation after traumatic brain injury: A revisited concept. *Shock* 16:165-71.
- Morykwas MJ, Kennedy A, Argenta JP, Argenta LC, 1999a. Use of subatmospheric pressure to prevent doxorubicin extravasation ulcers in a swine model. *J Surg Oncol.* Sep;72(1):14-7.
- Morykwas MJ, David LR, Schneider AM, Whang C, Jennings DA, Canty C, Parker D, White WL, Argenta LC, 1999b: Use of subatmospheric pressure to prevent progression of partial-thickness burns in a swine model. *J Burn Care Rehabil.* Jan-Feb;20(1 Pt 1):15-21.
- Morykwas MJ, Howell H, Bleyer AJ, Molnar JA, Argenta LC, 2002: The effect of externally applied subatmospheric pressure on serum myoglobin levels after a prolonged crush/ischemia injury. *J Trauma.* Sep;53(3):537-40.
- Moues CM, van Toorenenbergen AW, Huele F, Hop WC, Hovius SER, 2008: The role of topical negative pressure in wound repair: expression of biochemical markers in wound fluid repair during wound healing. *Wound Rep Reg* 16:488-94.
- Perez D, Wildi S, Dematines N, Bramkamp M, Koehler C, Clavien PA, 2007: Prospective evaluation of vacuum-assisted closure in abdominal compartment syndrome and severe abdominal sepsis. *J Am Coll Surg* 20:586-92.
- Raghupathi R, 2004: Cell death mechanisms following traumatic brain injury. *Brain Pathol* 14:215-222.
- Ritenour AE, Baskin TW, 2008: Primary blast injury: Update on diagnosis and treatment. *Crit Care Med* 36(7Supp):S311-17.
- Stannard JP, Robinson JT, Anderson ER, McGwin G, Volgas DA, Alonso JE, 2006: Negative pressure wound therapy to treat hematomas and surgical incisions following high-energy trauma. *J Trauma* 60:1301-06.
- Stechmiller JK, Kilpadi D, Childress B, Schultz GS, 2006: Effect of vacuum-assisted closure therapy on the expression of cytokines and proteases in wound fluid of adults with pressure ulcers. *Wound Rep Regen* 14:371-74.
- Thomale UW, Griebenow M, Mautes A, Beyer TF, Dohse NK, Stroop R, Sakowitz OW, Unterburg AW, Stover JF, 2007: Heterogeneous regional and temporal energetic impairment following controlled cortical impact injury in rats. *Neuro Res* 29:594-603.
- Timofeev I, Kirkpatrick PJ, Corteen E, Hiller M, Czosnyka M, Menon DK, Picakrd JD, Hutchinson PJ, 2006: Decompressive craniectomy in traumatic brain injury: outcome following protocol-driven therapy. *Acta Neurochir Suppl* 96:11-16.
- Unterberg AW, Stover J, Kress B, Kiening KL, 2004: Edema and brain trauma. *Neuroscience* 129:1021-29.
- Van den Brink WA, van Santbrink H, Steyerberg W, Avezaat CJJ, Suazo JAC, Hogesteegeer C, Jansen WJ, Kloos LM, Vermuelen J, Maas IR, 2000: Brain oxygen tension in severe head injury. *Neurosurg* 46:868-78.
- Van gossler CM, Horch RE, 2000: Rapid aggressive soft-tissue necrosis after beetle bite can be treated by radical necrectomy and vacuum suction-assisted closure. *J Cutan Med Surg* 4:219-22.
- Warden D: Military TBI During the Iraq and Afghanistan Wars, 2006. *J Head Trama Rehabil* 21:398-402.
- Yang CC, Chang DS, Webb LX, 2006: Vacuum-assisted closure for fasciotomy wounds following compartment syndrome of the leg. *J Surg Orthop Advances* 15:19-23.
- Zauner A, Doppenberg E, Woodward JJ, Allen C, Jebraili S, Young HF, Bullock R, 1997: Multiparametric continuous monitoring of brain metabolism and substrate delivery in neurosurgical patients. *Neuro Res* 19:275-73.
- Zoremba N, Schnoor J, Berens M, Kuhlen R, Rossaint R, 2007: Brain metabolism during a decrease in cerebral perfusion pressure caused by an elevated intracranial pressure in the porcine neocortex. *Anesth Analg* 105:744-50.