



NAVAL MEDICAL RESEARCH UNIT SAN ANTONIO

UTILIZING SPECTRAL TRANSCRANIAL DOPPLER TO CHARACTERIZE CEREBRAL HEMODYNAMICS IN A NON-HUMAN PRIMATE (RHESUS MACAQUE)

G. ANDREW PRATT III, MS; JACOB J. GLASER, MD FACS, CDR, MC USN;
FOREST R. SHEPPARD, MD FACS, CDR, MC USN

EXPEDITIONARY AND TRAUMA MEDICINE DEPARTMENT
COMBAT CASUALTY CARE AND OPERATIONAL MEDICINE DIRECTORATE

NAMRU-SA REPORT # 2017-92

DISTRIBUTION A – Approved for Public Release

Distribution authorized for public release and distribution is unlimited.

Declaration of Interest

The views expressed in this article are those of the author and do not necessarily reflect the official policy or position of the Department of the Navy, Department of Defense, nor the U.S. Government. This work was funded by Naval Medical Research Center's Advanced Medical Development Program and Office of Naval Research using work unit numbers G1501 and G1505, respectively. The study protocol was reviewed and approved by the 711th HPW/RHD JBSA-Fort Sam Houston Institutional Animal Care and Use Committee (IACUC) in compliance with all applicable Federal regulations governing the protection of animals in research. Mr. G. Andrew Pratt III is a contractor of the US Government, CDR Jacob J. Glaser and CDR Forest R. Sheppard are service members. This work was prepared as part of their official duties. Title 17 USC § 105 provides that copyright protection under this title is not available for any work of the US Government. Title 17 USC § 101 defines a US Government work as a work prepared by a military service member or employee of the US Government as part of that person's official duties.

Acknowledgements

The authors would like to acknowledge the contributions of Dr. Douglas K. Tadaki for his intellectual insight and Mr. Gerardo Rodriguez for his technical assistance.

Reviewed and Approved by:



Sylvain Cardin, Ph.D.
Chief Science Director
Chair, Scientific Review Board
Naval Medical Research Unit San Antonio
3650 Chambers Pass, BLDG 3610
Fort Sam Houston, TX 78234-6315

7/25/2017
Date



CAPT Elizabeth Montcalm-Smith, MSC USN
Commanding Officer
Naval Medical Research Unit San Antonio
3650 Chambers Pass, BLDG 3610
Fort Sam Houston, TX 78234-6315

7/25/2017

Date

Table of Contents

| | |
|-------------------------|----|
| Abbreviations | 4 |
| Executive Summary | 5 |
| Introduction..... | 6 |
| Methods..... | 8 |
| Results..... | 10 |
| Discussion..... | 11 |
| Conclusions..... | 12 |
| References..... | 13 |

Abbreviations

| | |
|-------------------|---|
| AALAC | Association for Assessment and Accreditation for Laboratory Animal Care International |
| ACA | Anterior Cerebral Artery |
| CTA | Computed Tomography Angiography |
| EDV | End Diastolic Velocity |
| EEG | Electroencephalography |
| ET | Endotracheal Tube |
| ETCO ₂ | End-Tidal Carbon Dioxide |
| IACUC | Institutional Animal Care and Use Committee |
| ICA | Internal Carotid Siphon |
| MAP | Mean Arterial Pressure |
| MCA | Middle Cerebral Artery |
| MFV | Mean Flow Velocity |
| MHz | Megahertz |
| MTF | Medical Treatment Facility |
| NHP | Non-human Primate |
| OA | Ophthalmic Artery |
| PI | Pulsatility Index |
| PSV | Peak Systolic Velocity |
| RI | Resistance Index |
| SD | Standard Deviation |
| SECNAVINST | Secretary of the Navy Instruction |
| StO ₂ | Tissue Oxygen Saturation |
| TBI | Traumatic Brain Injury |
| TCD | Transcranial Doppler |

Executive Summary

Background: Hemodynamic resuscitation methods are employed to attenuate tissue hypoxia and maintain circulatory homeostasis during hemorrhagic shock. There is increasing advocacy for ‘permissive hypotension’ resuscitative methods to prevent exsanguination. While data supports this strategy to decrease hemorrhage, questions remain regarding its physiologic effect on the brain. Transcranial Doppler (TCD) ultrasonography is a non-invasive modality that can be used to monitor cerebral perfusion during resuscitation. Utilizing a non-human primate (NHP) model, our goal was to use TCD ultrasonography to characterize normal cerebral hemodynamics, allowing for future comparative analyses of cerebral hemodynamics in animal models of polytraumatic hemorrhagic shock. **Materials and Methods:** Concurrent with an ongoing NHP protocol, the ophthalmic artery (OA) was insonated to establish baseline TCD values. A transorbital acoustic window was used, imaging was obtained with a 2.0 MHz transducer probe. OA was chosen because the transtemporal window for middle cerebral artery (MCA) resulted in suboptimal waveforms. **Results:** The following TCD results represent the mean \pm standard deviation, n = 10. Pulsatility index (1.66 ± 0.33), mean flow velocity (MFV) (21.64 ± 5.48 cm/s), peak systolic velocity (45.46 ± 5.48 cm/s), end diastolic velocity (9.84 ± 3.91 cm/s) and resistance index (0.79 ± 0.08). **Conclusions:** We discovered that Rhesus macaques are absent of an adequate transtemporal acoustic window for MCA insonation, and normal resting OA MFV pressure in NHPs mimics reported OA MFV in humans. This data is foundational for our future studies to evaluate cerebral hemodynamics during hemorrhage and the degrees of severity in hemorrhagic shock. Our future goals include the utilization of TCD technology to elucidate a safety threshold for permissive hypotensive resuscitation or aggressive fluid resuscitation as it pertains to cerebral blood flow.

INTRODUCTION

In the United States, injury accounts for one third of deaths under the age of 44¹. Of these injuries, hemorrhage is a major cause of death¹⁻³ second only to traumatic brain injuries¹. A retrospective analysis by Eastridge *et al.* 2012 evaluated the outcomes of wounded military personnel who died of injuries prior to reaching a medical treatment facility (MTF). Of those pre-MTF deaths, hemorrhagic shock accounted for 90% of potentially survivable deaths in the battlefield⁴. Hemodynamic resuscitation methods are employed to attenuate tissue hypoxia and maintain circulatory homeostasis thereby protecting end organ function⁵, and medical standard of care for volume replacement is rapid infusion of crystalloid solution or blood products⁶. There is gaining advocacy for ‘permissive hypotension’ resuscitative methods, the strategy of which is to administer fluid to maintain a systolic pressure of 90 mmHg or below until definitive hemostasis is obtained, most often surgically. The intent of this strategy is to reduce ongoing bleeding due to loss of thrombus (ie. prevent ‘popping of the clot’) attributed to increased vascular hydrostatic pressure^{5, 7}. Questions remain regarding the safety of this strategy, specifically the effects of prolonged hypotension on the brain and neurologic outcomes. This strategy is not recommended in the setting of traumatic brain injury (TBI), but animal models suggest cerebral derangements even in the absence of direct TBI. Defining the limits of cerebral blood flow is critical to the safe implementation of a permissive hypotension strategy.

Transcranial Doppler (TCD) ultrasonography is an FDA approved non-invasive modality utilized to evaluate real-time cerebral hemodynamics. Spectral Doppler waveforms are visual displays of blood flow velocities within a specified cross-sectional area of blood vessel as a time-velocity (i.e. cm/s)¹⁶. The technology employs the Doppler Effect and the Bernoulli principal to determine vessel blood flow velocities^{16, 17}. Low frequency transducers (≤ 2 MHz) insonate

intracranial vessels through cerebral ‘acoustic windows’ to offer real-time evaluation of cerebral hemodynamics¹⁶⁻¹⁸. Rune Aaslid et al. (1982) first demonstrated the clinical utility of TCD to assess arterial flow velocities in patients¹⁹. Currently, TCD is clinically utilized in hemorrhagic stroke, ischemic stroke, and traumatic brain injury²⁰. It has been utilized in numerous non-human primate (NHP) studies as a non-invasive modality to evaluate blood flow velocity, structure and function of organs such as brain, lung and heart¹³⁻¹⁵. During hemorrhagic shock, compensatory and auto-regulatory mechanisms are activated to preserve cerebral perfusion²¹, and changes in cerebral blood flow due to hypotension can have permanent deleterious effects²². TCD is an ideal modality to track these changes real time.

There are no reported spectral TCD characterizations of cerebral indices during profound hemorrhagic shock. Utilizing non-human primate Rhesus macaques from an ongoing study of polytrauma and hemorrhagic shock (Sheppard et al. submitted for publication), our goal was to employ a non-invasive TCD ultrasound system to characterize normal cerebral hemodynamics for the following cerebral indices prior to traumatic injury and hemorrhagic shock: mean flow velocity (MFV), peak systolic velocity (PSV), end diastolic velocity (EDV), pulsatility index (PI) and resistance index (RI). Establishing normal values of cerebral perfusion in our NHP model would facilitate defining baseline values for future comparative analyses of cerebral hemodynamics at various time points of polytraumatic hemorrhagic shock. This data does not exist in the literature and represents a critical gap in translational research knowledge.

MATERIALS AND METHODS

Ethical Approval and Accreditation:

The study protocol was approved by the Institutional Animal Care and Use Committee (IACUC) at the 711th Human Performance Wing, Joint Base San Antonio-Fort Sam Houston, and conducted in accordance with the Guide for the Care and Use of Laboratory Animals, Institute of Laboratory Animals Resources, National Research Council, National Academy Press, 2011. All procedures were performed in facilities accredited by the Association for Assessment and Accreditation for Laboratory Animal Care International (AAALAC).

Animal protocol:

Rhesus Macaques utilized in this study were housed in compliance with the Secretary of the Navy Instruction (SECNAVINST) 3900.38C regulations. Ten male Rhesus Macaques (n=10) weighing 8-12 kilograms and aging 5-12 years were utilized, all of which were undergoing other approved research protocols at this institution.

Food and water was restricted for 12 hours prior to surgery. NHPs were sedated with Telazol (3.0mg/kg), pre-medicated with an analgesic (Buprenex 0.03mg/kg) and weighed. Airway was intubated and animals were placed on a Dräger Apollo Anesthesia Workstation (Dräger Medical Inc., Telford, PA, USA) with volume-controlled respiration (10mL/kg) at 12-15 breaths per minute, FiO₂ of 21-25% and isoflurane (1.0-2.0%) inhalational anesthesia. Core body temperature was monitored continuously and maintained between 36.0-38.0°C.

The right femoral artery and vein were cannulated to facilitate blood sampling and continuous blood pressure monitoring. The left femoral artery was cannulated to facilitate the trauma protocol hemorrhage.

Systemic perfusion monitoring was also conducted via end-tidal carbon dioxide (ETCO₂) and tissue oxygen saturation (StO₂). Deltoid StO₂ was monitored continuously using an InSpectra™ StO₂ Tissue Oxygenation Monitor (Hutchinson Technology Inc., Hutchinson, MN, USA).

Transcranial ultrasonography:

Initially, the middle cerebral artery (MCA) was chosen for cerebral monitoring through the transtemporal acoustic window. However, MCA insonation yielded inconsistent and suboptimal spectral waveforms. To monitor cerebral perfusion, the ophthalmic artery (OA) was insonated through the orbital acoustic window using a ROBOTOC2MD TCD (Multigon Industries Inc., Yonkers, NY) ultrasound system. To maintain reproducibility, 2 researchers who have both performed over 270 TCD scans were tasked for this study. Utilizing a 2.0 MHz transducer probe, placed over the closed eyelid and angled slightly medially, the ophthalmic artery was identified by waveform. Conductive ultrasound gel was utilized to enhance Doppler signal. Acoustic signal was recorded using ROBOTOC2MD TCD system software package. After identifying and acquiring adequate waveforms, acoustic signals were recorded continuously for 30 seconds. Continuous per second data for the following indices were recorded, calculated and displayed by the ROBOTOC2MD TCD system software: MFV, PSV, EDV and PI. Resistance index was calculated as: $RI = (PSV - EDV)/PSV^{23}$. Concurrent

systemic hemodynamics were recorded to allow for comparative analysis. Data is presented for each index as the mean of 30 seconds of continuous data \pm standard deviation (SD), n = 10.

RESULTS

Cerebral and Systemic Perfusion Indices at Rest

In a cohort of 10 healthy anesthetized male Rhesus macaques, spectral TCD ultrasonography was employed to characterize normal cerebral hemodynamics. The ophthalmic artery (OA) was insonated through the transorbital window. Blood flow of the ophthalmic artery travels towards the transducer and is represented as a Doppler shift that is displayed as peaks of sinusoidal like waveforms (Figure 1). TCD ultrasonography demonstrated the following outcomes for these cerebral perfusion indices as normal rates or values for Rhesus macaques: PI (1.66 ± 0.33), MFV (21.64 ± 5.48 cm/s), PSV (45.46 ± 5.48 cm/s), EDV (9.84 ± 3.91 cm/s) and RI (0.79 ± 0.08) (Table 1A, Figures 2A-F). Systemic perfusion was monitored by tissue oxygen saturation (StO₂) and end tidal CO₂ (ETCO₂). Normal resting values for StO₂ was (89.56 ± 8.28 %) with an ETCO₂ pressure of (43.00 ± 2.87 mmHg) (Table 1B). Attenuation of blood pressure (Table 1B) is a common characteristic of anesthesia and fasting restrictions imposed 12 hours preceding surgical procedure. However, invasive continuous blood pressure monitoring demonstrated normal values of systolic pressure (83.56 ± 14.67 mmHg), diastolic pressure (54.33 ± 7.94 mmHg) and mean arterial pressure (MAP) (70.65 ± 5.33 mmHg) (Table 1B).

DISCUSSION

Animal models of hemorrhage and shock are employed to develop new therapies and resuscitative adjuncts that are translatable to human trauma patients. In this study, concurrent with other ongoing protocols, NHPs were selected for their phylogenetic and anatomic similarity to humans, with consistent anatomic analogy in cerebral vasculature. The use of hypotensive resuscitation^{24, 25} has steadily increased over the last 20 years. The rapid infusion of fluids has contributed to an increase in blood pressure that can lead to the loss of formed thrombi, ‘popping the clot,’ in addition to hemodilution of coagulation products within the blood^{26, 28}. In contrast, hypotension increases morbidity and mortality in trauma patients with traumatic brain injury (TBI)^{29, 30}, and it has been reported that intraoperative hypotension is a common secondary insult with TBI victims³¹. According to the guidelines by the Brain Trauma Foundation, hypotension must be avoided and systolic pressure must remain above 90 mmHg³² with some groups suggesting systolic pressure of >110 mmHg is necessary for improved overall patient outcome³³.

It has been shown that the quality of systemic perfusion is not always indicative of the quality of cerebral perfusion. The monitoring of patients in shock requires the use of invasive techniques such as arterial line placement to evaluate circulatory pressure and signs of hypoperfusion^{22, 34, 35}; but generally only changes in systemic hemodynamics are monitored to guide therapy^{35, 36}, without regard to real time cerebral flow dynamics. Utilizing non-invasive spectral TCD offers real-time continuous monitoring of cerebral perfusion that could be implemented in pre- and interim-phases of care as well as post-surgical intensive care^{18, 37, 38}.

We discovered that Rhesus macaques of this size are absent of an adequate transtemporal acoustic window for middle cerebral artery (MCA) insonation, a limitation seen in

approximately 10 – 20% of humans³⁹⁻⁴¹. Previous investigations have demonstrated the efficacy and utility of transorbital insonation of the OA in the absence of a transtemporal window to evaluate cerebral hemodynamics⁴²⁻⁴⁴ and our data is comparable to these human data.

We have established values for normal cerebral OA flow velocities in NHPs which are comparable to human OA MFV of (21±5 cm/s)^{16, 23, 45}.

These data provide a baseline data set to compare against, within the same species, during research on cerebral hemodynamics in shock and TBI. Given the comparable values to human data, this data is highly translatable to human trauma patients, and may allow for more targeted resuscitation protocols from the translational data obtained during animal shock protocols.

CONCLUSION

The results of this study established normal flow velocities and vascular indexes of healthy Rhesus macaques. Additionally, it elucidated the limitations of MCA insonation through the transtemporal acoustic window and validated the contingent approach of OA insonation through the transorbital window. This data is foundational for our future studies to evaluate the hemodynamics of cerebral perfusion during hemorrhage across varying degrees and severity of hemorrhagic shock. This data also establishes baseline values for NHP cerebral blood flow that can be capitalized upon in a multitude of research arenas. Our future perspective is to utilize TCD technology to elucidate a threshold value that can better determine when it is most appropriate to employ permissive hypotensive resuscitation or aggressive fluid resuscitation in the setting of hemorrhage and trauma.

REFERENCES

1. Kauvar DS, Lefering R, Wade CE. Impact of hemorrhage on trauma outcome: an overview of epidemiology, clinical presentations, and therapeutic considerations. *J Trauma*. 2006; 60(6 Suppl):S3-11.
2. Convertino VA, Howard JT, Hinojosa-laborde C, et al. Individual-Specific, Beat-to-beat Trending of Significant Human Blood Loss: The Compensatory Reserve. *Shock*. 2015;44 Suppl 1:27-32.
3. Morrison CA, Carrick MM, Norman MA, et al. Hypotensive resuscitation strategy reduces transfusion requirements and severe postoperative coagulopathy in trauma patients with hemorrhagic shock: preliminary results of a randomized controlled trial. *J Trauma*. 2011;70(3):652-63.
4. EASTRIDGE BJ, MABRY RL, SEGUIN P, et al. Death on the battlefield (2001-2011): implications for the future of combat casualty care. *J Trauma Acute Care Surg*. 2012;73(6 Suppl 5):S431-7.
5. Libert N, Harrois A, Duranteau J. Haemodynamic coherence in haemorrhagic shock. *Best Pract Res Clin Anaesthesiol*. 2016;30(4):429-435.
6. Bedreag OH, Papurica M, Rogobete AF, et al. New perspectives of volemic resuscitation in polytrauma patients: a review. *Burns Trauma*. 2016;4:5.
7. Bickell WH, Wall MJ, Pepe PE, et al. Immediate versus delayed fluid resuscitation for hypotensive patients with penetrating torso injuries. *N Engl J Med*. 1994;331(17):1105-9.
8. Rosenthal ES. The utility of EEG, SSEP, and other neurophysiologic tools to guide neurocritical care. *Neurotherapeutics*. 2012;9(1):24-36.

9. Foreman B, Claassen J. Quantitative EEG for the detection of brain ischemia. *Crit Care*. 2012;16(2):216.
10. Kistka H, Dewan MC, Mocco J. Evidence-based cerebral vasospasm surveillance. *Neurol Res Int*. 2013;2013:256713.
11. Macdonald RL. Delayed neurological deterioration after subarachnoid haemorrhage. *Nat Rev Neurol*. 2014;10(1):44-58.
12. Hänggi D. Monitoring and detection of vasospasm II: EEG and invasive monitoring. *Neurocrit Care*. 2011;15(2):318-23.
13. Schatlo B, Gläser S, Zauner A, Thompson BG, Oldfield EH, Pluta RM. Continuous neuromonitoring using transcranial Doppler reflects blood flow during carbon dioxide challenge in primates with global cerebral ischemia. *Neurosurgery*. 2009;64(6):1148-54.
14. Reyes LF, Restrepo MI, Hinojosa CA, et al. A Non-Human Primate Model of Severe Pneumococcal Pneumonia. *PLoS ONE*. 2016;11(11):e0166092.
15. Tang HL, Wang LL, Cheng G, Wang L, Li S. Evaluation of the cardiovascular function of older adult Rhesus monkeys by ultrasonography. *J Med Primatol*. 2008;37(2):101-8.
16. Kirsch JD, Mathur M, Johnson MH, Gowthaman G, Scoutt LM. Advances in transcranial Doppler US: imaging ahead. *Radiographics*. 2013;33(1):E1-E14.
17. D'Andrea A, Conte M, Cavallaro M, et al. Transcranial Doppler ultrasonography: From methodology to major clinical applications. *World J Cardiol*. 2016;8(7):383-400.
18. Kassab MY, Majid A, Farooq MU, et al. Transcranial Doppler: an introduction for primary care physicians. *J Am Board Fam Med*. 2007;20(1):65-71.
19. Aaslid R, Markwalder TM, Nornes H. Noninvasive transcranial Doppler ultrasound recording of flow velocity in basal cerebral arteries. *J Neurosurg*. 1982;57(6):769-774

20. Glaser JJ, Vasquez M, Cardarelli C, et al. Through the looking glass: early non-invasive imaging in TBI predicts the need for interventions. *Trauma Surg. & Acute Care Open*. 2016;1(1)e000019.
21. Rickards CA. Cerebral Blood-Flow Regulation During Hemorrhage. *Compr Physiol*. 2015;5(4):1585-1621.
22. Wilson M, Davis DP, Coimbra R. Diagnosis and monitoring of hemorrhagic shock during the initial resuscitation of multiple trauma patients: a review. *J Emerg Med*. 2003;24(4):413-422.
23. White H, Venkatesh B. Applications of transcranial Doppler in the ICU: a review. *Intensive Care Med*. 2006;32(7):981-94.
24. Morrison CA, Carrick MM, Norman MA, et al. Hypotensive resuscitation strategy reduces transfusion requirements and severe postoperative coagulopathy in trauma patients with hemorrhagic shock: preliminary results of a randomized controlled trial. *J Trauma*. 2011;70(3):652-63.
25. Curry N, Davis PW. What's new in resuscitation strategies for the patient with multiple trauma?. *Injury*. 2012;43(7):1021-8.
26. Carrick MM, Leonard J, Slone DS, Mains CW, Bar-or D. Hypotensive Resuscitation among Trauma Patients. *Biomed Res Int*. 2016;2016:8901938.
27. Cannon WB, Fraser J, Cowell EM. The preventive treatment of wound shock. *JAMA*. 1918; 70:618–621.
28. Gourgiotis S, Gemenetzis G, Kocher HM, Aloizos S, Salemis NS, Grammenos S. Permissive hypotension in bleeding trauma patients: helpful or not and when?. *Crit Care Nurse*. 2013;33(6):18-24.

29. Garvin R, Venkatasubramanian C, Lumba-brown A, Miller CM. Emergency Neurological Life Support: Traumatic Brain Injury. *Neurocrit Care*. 2015;23 Suppl 2:S143-54.
30. Earle SA, De moya MA, Zuccarelli JE, Norenberg MD, Proctor KG. Cerebrovascular resuscitation after polytrauma and fluid restriction. *J Am Coll Surg*. 2007;204(2):261-75.
31. Tobin JM, Dutton RP, Pittet JF, Sharma D. Hypotensive resuscitation in a head-injured multi-trauma patient. *J Crit Care*. 2014;29(2):313.e1-5.
32. Stahel PF, Smith WR, Moore EE. Hypoxia and hypotension, the "lethal duo" in traumatic brain injury: implications for prehospital care. *Intensive Care Med*. 2008;34(3):402-4.
33. Berry C, Ley EJ, Bukur M, et al. Redefining hypotension in traumatic brain injury. *Injury*. 2012;43(11):1833-7.
34. Corradi F, Brusasco C, Vezzani A, et al. Hemorrhagic shock in polytrauma patients: early detection with renal Doppler resistive index measurements. *Radiology*. 2011;260(1):112-118.
35. Gutierrez G, Reines HD, Wulf-gutierrez ME. Clinical review: hemorrhagic shock. *Crit Care*. 2004;8(5):373-381.
36. Crookes BA, Cohn SM, Bloch S, et al. Can near-infrared spectroscopy identify the severity of shock in trauma patients?. *J Trauma*. 2005;58(4):806-813.
37. Kincaid MS. Transcranial Doppler ultrasonography: a diagnostic tool of increasing utility. *Curr Opin Anaesthesiol*. 2008;21(5):552-9.
38. Neulen A, Greke C, Prokesch E, König J, Wertheimer D, Giese A. Image guidance to improve reliability and data integrity of transcranial Doppler sonography. *Clin Neurol Neurosurg*. 2013;115(8):1382-8.

39. Tsivgoulis G, Alexandrov AV, Sloan MA. Advances in transcranial doppler ultrasonography. *Curr Neurol and Neurosci Rep.* 2009;9(1): 46-54.
40. Moppett IK, Mahajan RP. Transcranial Doppler ultrasonography in anaesthesia and intensive care. *Br J Anaesth.* 2004;93(5):710-24.
41. Marinoni M, Ginanneschi A, Forleo P, Amaducci L. Technical limits in transcranial Doppler recording: inadequate acoustic windows. *Ultrasound Med Biol.* 1997;23(8):1275-7.
42. Jaipersad TS, Saedon M, Tiivas C, Marshall C, Higman DJ, Imray CH. Perioperative transorbital Doppler flow imaging offers an alternative to transcranial Doppler monitoring in those patients without a temporal bone acoustic window. *Ultrasound Med Biol.* 2011;37(5):719-722.
43. Saedon M, Dilshad A, Tiivas C, et al. Prospective validation study of transorbital Doppler ultrasound imaging for the detection of transient cerebral microemboli. *Br J Surg.* 2014;101(12):1551-1555.
44. Soldatos T, Karakitsos D, Wachtel M, et al. The value of transcranial Doppler sonography with a transorbital approach in the confirmation of cerebral circulatory arrest. *Transplant Proc.* 2010;42(5):1502-1506.
45. Naqvi J, Yap KH, Ahmad G, Ghosh J. Transcranial Doppler ultrasound: a review of the physical principles and major applications in critical care. *Int J Vasc Med.* 2013;2013:629378.

Table 1. Normal Baseline NHP Cerebral and Systemic Characteristics. Table data values are expressed as the mean, (n = 10).

A.

Baseline OA Cerebral Indices NHP

| Clinical Index | Value | | +/- (STDEV) |
|------------------------|-------|------|-------------|
| Pulsatility Index | 1.66 | - | 0.33 |
| Mean Flow Velocity | 21.64 | cm/s | 5.48 |
| Peak Systolic Velocity | 45.46 | cm/s | 5.48 |
| End Diastolic Velocity | 9.84 | cm/s | 3.91 |
| Resistance Index | 0.79 | - | 0.08 |

B.

Baseline Systemic Indices NHP

| Clinical Index | Value | | +/- (STDEV) |
|-------------------|-------|------|-------------|
| StO ₂ | 89.56 | % | 8.28 |
| ETCO ₂ | 43.00 | mmHg | 2.87 |
| Systolic | 83.56 | mmHg | 14.67 |
| Diastolic | 54.33 | mmHg | 7.94 |
| MAP | 70.65 | mmHg | 5.33 |

Figure 1: Transcranial Doppler spectral Doppler insonation of the intracranial ophthalmic artery. Ultrasound beam with a transmission frequency of ≤ 2.0 MHz through the transorbital window insonates the ophthalmic artery.

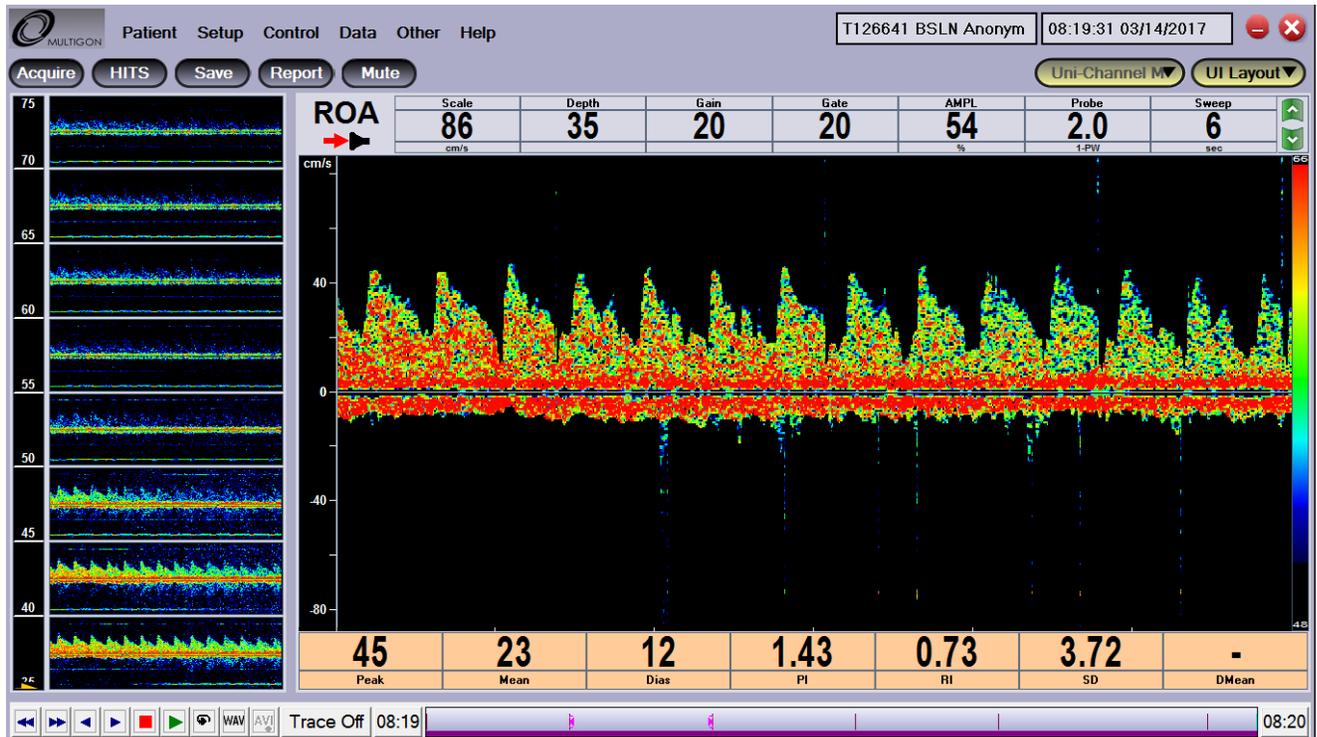

Figure 2. Normal cerebral indices at rest for Rhesus macaques. The ophthalmic artery was insonated through the transorbital window. The x-axis identifies the cerebral index, the y-axis values corresponds to flow velocities or a calculated vascular index. Flow velocities are presented in centimeters per second (cm/s), index values are calculated values and are represented numerically. Dot plots represent the population and display the mean \pm standard deviation (n = 10).



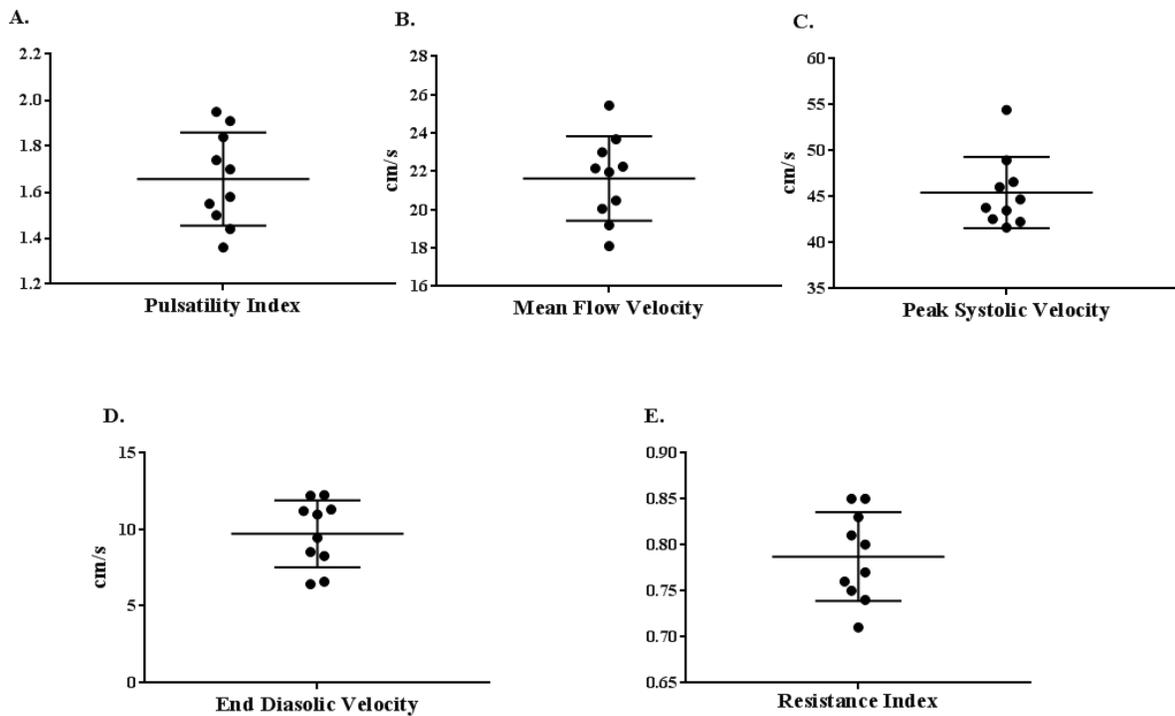

| | | | | |
|--|-------------|------------------------------------|--|---|
| REPORT DOCUMENTATION PAGE | | | | |
| The public reporting burden for this collection of information is estimated to average 1 hour per response, including the time for reviewing instructions, searching existing data sources, gathering and maintaining the data needed, and completing and reviewing the collection of information. Send comments regarding this burden estimate or any other aspect of this collection of information, including suggestions for reducing the burden, to Washington Headquarters Services, Directorate for Information Operations and Reports, 1215 Jefferson Davis Highway, Suite 1204, Arlington, VA 22202-4302, Respondents should be aware that notwithstanding any other provision of law, no person shall be subject to any penalty for failing to comply with a collection of information if it does not display a currently valid OMB Control number. PLEASE DO NOT RETURN YOUR FORM TO THE ABOVE ADDRESS. | | | | |
| 1. Report Date (DD MM YY) 16 05 17 | | 2. Report Type TECHNICAL REPORT | | 3. DATES COVERED (from - to) 11 2016 – 03 2017 |
| 4. TITLE AND SUBTITLE UTILIZING SPECTRAL TRANSCRANIAL DOPPLER TO CHARACTERIZE CEREBRAL HEMODYNAMICS IN A NON-HUMAN PRIMATE (RHESUS MACAQUE) | | | 5a. Contract Number: 5b. Grant Number: 5c. Program Element: 5d. Project Number: 5e. Task Number: 5f. Work Unit Number: G1501, G1505 | |
| 6. AUTHORS G. Andrew Pratt III, MS; J. Glaser, MD FACS, MC USN; Forest R. Sheppard, MD FACS, CDR, MC USN | | | 9 PERFORMING ORGANIZATION REPORT NUMBER Report No. 2017-92 | |
| 7. PERFORMING ORGANIZATION NAME AND ADDRESS Naval Medical Research Unit San Antonio 3650 Chambers Pass, Bldg. 3610 JBASA, Fort Sam Houston, TX 78234-6315 | | | | |
| 8. SPONSORING/MONITORING AGENCY NAME AND ADDRESS Navy Advanced Medical Development Program, Naval Medical Research Center, Silver Springs, Maryland Office of Naval Research, One Liberty Center, Arlington, Virginia | | | | |
| 10. SPONSORS/MONITOR'S ACRONYM(S) AMD, ONR | | | | |
| 11. SPONSOR/MONITOR'S REPORT NUMBER(S) | | | | |
| 12. DISTRIBUTION/AVAILABILITY STATEMENT Distribution A | | | | |
| 13. SUPPLEMENTARY NOTES None | | | | |
| 14. ABSTRACT Background: Hemodynamic resuscitation methods are employed to attenuate tissue hypoxia and maintain circulatory homeostasis during hemorrhagic shock. There is increasing advocacy for 'permissive hypotension' resuscitative methods to prevent exsanguination. While data supports this strategy to decrease hemorrhage, questions remain regarding its physiologic effect on the brain. Transcranial Doppler (TCD) ultrasonography is a non-invasive modality that can be used to monitor cerebral perfusion during resuscitation. Utilizing a non-human primate (NHP) model, our goal was to use TCD ultrasonography to characterize normal cerebral hemodynamics, allowing for future comparative analyses of cerebral hemodynamics in animal models of polytraumatic hemorrhagic shock. Materials and Methods: Concurrent with an ongoing NHP protocol, the ophthalmic artery (OA) was insonated to establish baseline TCD values. A transorbital acoustic window was used, imaging was obtained with a 2.0 MHz transducer probe. OA was chosen as the transtemporal window for middle cerebral artery (MCA) resulted in suboptimal waveforms. Results: The following TCD results represent the mean ± standard deviation, n = 10. Pulsatility index (1.66±0.33), mean flow velocity (MFV) (21.64±5.48 cm/s), peak systolic velocity (45.46±5.48 cm/s), end diastolic velocity (9.84±3.91 cm/s) and resistance index (0.79±0.08). Conclusions: We discovered that Rhesus macaques are absent of an adequate transtemporal acoustic window for MCA insonation, and normal resting OA MFV pressure in NHPs mimics reported OA MFV in humans. This data is foundational for our future studies to evaluate cerebral hemodynamics during hemorrhage and the degrees of severity in hemorrhagic shock. Our future goals include the utilization of TCD technology to elucidate a safety threshold for permissive hypotensive resuscitation or aggressive fluid resuscitation as it pertains to cerebral blood flow. | | | | |
| 15. SUBJECT TRMS Cerebral perfusion, transcranial Doppler (TCD), ultrasonography, polytrauma, hemorrhagic shock, non-human primate (NHP), Rhesus macaque | | | | |
| 16. SECURITY CLASSIFICATION OF: | | | 17. LIMITATION OF ABSTRACT | 18. NUMBER OF PAGES 22 |
| a. REPORT | b. ABSTRACT | b. THIS PAGE | | |
| UNCL | UNCL | UNCL | UNCL | 19a. NAME OF RESPONSIBLE PERSON Elizabeth Montcalm-Smith, CAPT, MSC USN, NAMRU-SA CO |
| | | | | 19b. TELEPHONE NUMBER (INCLUDING AREA CODE) COMM/DSN: (210) 539-5334 (DSN: 389-5334) |